

Prognostic Value of Apparent Diffusion Coefficient (ADC) in Patients with Diffuse Gliomas

Bušić, Marija; Rumboldt, Zoran; Čerina, Dora; Bušić, Željko; Dolić, Krešimir

Source / Izvornik: **Cancers, 2024, 16**

Journal article, Published version

Rad u časopisu, Objavljena verzija rada (izdavačev PDF)

<https://doi.org/10.3390/cancers16040681>

Permanent link / Trajna poveznica: <https://urn.nsk.hr/urn:nbn:hr:184:268345>

Rights / Prava: [Attribution 4.0 International](#)/[Imenovanje 4.0 međunarodna](#)

Download date / Datum preuzimanja: **2024-09-27**



Repository / Repozitorij:

[Repository of the University of Rijeka, Faculty of Medicine - FMRI Repository](#)



Article

Prognostic Value of Apparent Diffusion Coefficient (ADC) in Patients with Diffuse Gliomas

Marija Bušić¹, Zoran Rumboldt², Dora Čerina³, Željko Bušić¹ and Krešimir Dolić^{1,4,5,*}

¹ Department of Diagnostic and Interventional Radiology, University Hospital Split, Spinčićeva 1, 21000 Split, Croatia; mbusic@kbsplit.hr (M.B.); zebusic@kbsplit.hr (Ž.B.)

² School of Medicine, University of Rijeka, Ulica Braće Branchetta 20/1, 51000 Rijeka, Croatia; zoran.rumboldt@uniri.hr

³ Department of Oncology, University Hospital Split, Spinčićeva 1, 21000 Split, Croatia; dcerina@kbsplit.hr

⁴ School of Medicine, University of Split, Šoltanska 1, 21000 Split, Croatia

⁵ University Department of Health Studies, University of Split, Ulica Ruđera Boškovića 35, 21000 Split, Croatia

* Correspondence: kdolic@mefst.hr

Simple Summary: This retrospective study aimed to analyze ADC values in the tissue surrounding enhancing gliomas and in the normal-appearing white matter. The goal was to find potential correlations of these values with treatment response and survival of patients. Patients, divided into short and long survival groups, underwent stereotactic biopsy or maximal surgical resection, followed by concomitant radio-chemotherapy. Baseline and follow-up MRI scans revealed significant differences in NAWM ADC values between the groups. Overall, the study suggests that ADC values in NAWM could serve as a prognostic biomarker for diffuse glioma patients.

Abstract: This study aimed to evaluate potential posttreatment changes in ADC values within the tissue surrounding the enhancing lesion, particularly in areas not exhibiting MRI characteristics of involvement. Additionally, the objective was to investigate the correlations among ADC values, treatment response, and survival outcomes in individuals diagnosed with gliomas. This retrospective study included a total of 49 patients that underwent either stereotactic biopsy or maximal surgical resection. Histologically confirmed as Grade III or IV gliomas, all cases adhered to the 2016 and 2021 WHO classifications, with subsequent radio-chemotherapy administered post-surgery. Patients were divided into two groups: short and long survival groups. Baseline and follow-up MRI scans were obtained on a 1.5 T MRI scanner. Two ROI circles were positioned near the enhancing area, one ROI in the NAWM ipsilateral to the neoplasm and another symmetrically in the contralateral hemisphere on ADC maps. At follow-up there was a significant difference in both ipsilateral and contralateral NAWM between the two groups, -0.0857 ($p = 0.004$) and -0.0607 ($p = 0.037$), respectively. There was a weak negative correlation between survival and ADC values in ipsilateral and contralateral NAWM at the baseline with the correlation coefficient -0.328 ($p = 0.02$) and -0.302 ($p = 0.04$), respectively. The correlation was stronger at the follow-up. The findings indicate that ADC values in normal-appearing white matter (NAWM) may function as a prognostic biomarker in patients with diffuse gliomas.

Keywords: glioma; magnetic resonance imaging; apparent diffusion coefficient; biomarkers



Citation: Bušić, M.; Rumboldt, Z.; Čerina, D.; Bušić, Ž.; Dolić, K. Prognostic Value of Apparent Diffusion Coefficient (ADC) in Patients with Diffuse Gliomas. *Cancers* **2024**, *16*, 681. <https://doi.org/10.3390/cancers16040681>

Academic Editors: M. Walid Qoronfleh and Nader Al-Dewik

Received: 14 January 2024

Revised: 30 January 2024

Accepted: 3 February 2024

Published: 6 February 2024



Copyright: © 2024 by the authors. Licensee MDPI, Basel, Switzerland. This article is an open access article distributed under the terms and conditions of the Creative Commons Attribution (CC BY) license (<https://creativecommons.org/licenses/by/4.0/>).

1. Introduction

Gliomas are the most common primary brain neoplasms, with glioblastomas (GBM) accounting for 49.1% of malignant brain tumors [1]. GBM, the most aggressive primary brain neoplasm in the adult population, has a poor prognosis with a mean survival of 12–14 months [2–4]. The current standard of care includes maximum surgical resection followed by radiotherapy combined with chemotherapy (concurrent chemo-radiation) [2,4]. The scope of surgery is based on preoperative imaging and whether the tumor is located near an eloquent region of the brain [5]. The extent of resection is an important prognostic

factor, as patients with a larger residual tumor volume have a shorter survival time. When surgery cannot be performed safely (because of the location or the patient's clinical condition) a stereotactic biopsy is performed [4–6]. Radiotherapy allows for improved local control and increased survival [4,7]. Most patients with diffuse gliomas receive concurrent chemotherapy with an alkylating agent, primarily temozolomide, as it has a better safety profile than other alkylating agents [4,8].

Gliomas have specific growth patterns, spreading perineuronally, perivascularly and perifascicularly [9]. Because of their invasive growth, it is essentially impossible to completely remove diffuse gliomas. Residual neoplastic cells will likely be the source of disease progression, but these areas of infiltrative growth cannot be reliably visualized on MRI [10]. Various biomarkers that might guide the treatment strategy and predict the response to therapy have been investigated; however, none were sufficiently reliable.

Brain MRI is the standard of reference for detection and evaluation of brain tumors [4,11], based on which a biopsy or a surgical resection may be performed to provide a tissue sample for the definitive pathohistological diagnosis [4]. Functional imaging methods are performed on a regular basis to better characterize neoplastic brain lesions. Diffusion MR imaging is used to evaluate the molecular function and micro-architecture of the tissues, by probing water diffusion over distances that correspond to typical cell sizes. Apparent diffusion coefficient (ADC) maps are calculated to remove the inherent T2-weighting of diffusion-weighted imaging (DWI) and represent a measure of average diffusion of water molecules within each voxel. As cell membranes are one of the factors that impede diffusion, an increase in cell density, and therefore membrane density, leads to a decrease in diffusivity. ADC maps are therefore able to differentiate highly cellular from acellular regions. Tissues with high cellularity have low ADC values (low diffusivity) as the mobility of water protons is impeded [3,12–14]. It has been shown that ADC values in the regions surrounding the neoplastic signal abnormality allow for differentiation of low-grade from high-grade gliomas [15]. Additionally, significantly elevated diffusivity was found in the contralateral normal-appearing white matter (NAWM) of glioma patients, grades II to IV [16].

The diffusivity of neoplastic tissue, as can be identified on MRI, has been extensively investigated and reported in the literature. We decided to analyze ADC values in the tissue surrounding enhancing gliomas in order to look for potential associations with the aggressiveness of the lesions, treatment response, and survival of patients. The goal of this research was to assess whether there are posttreatment changes of ADC values in the tissue surrounding the preoperative enhancing lesion, which does not appear involved by MRI characteristics, and in the contralateral brain. The second goal was to establish whether ADC values correlate with treatment response and survival in patients with high-grade gliomas. We hypothesized that patients with more aggressive tumors and microscopic infiltrative disease would have lower ADC values in the NAWM and that these changes could serve as a potential prognostic biomarker in patients with diffuse gliomas.

2. Materials and Methods

The study adhered to the principles outlined in the Helsinki Declaration, as approved by the ethical committee.

A total of 49 patients were included in this retrospective study. All patients were diagnosed and treated from 2016 to 2021 in a single center. Patients diagnosed and treated before 2016 were excluded as the imaging studies were not available in PACS. Other exclusion factors were a lack of baseline or follow-up MRI, a lack of diffusion imaging, and prominent artifacts rendering MR images unsuitable for the measurement of ADC values.

Patients with grade III or IV (high-grade) gliomas were selected for this study. The included patients had either a stereotactic biopsy or a maximum surgical resection following the baseline MRI. Surgical resection was performed whenever possible (tumor in a non-eloquent region and favorable clinical status of the patient). A total of 42 patients

underwent surgical resection and seven patients had a stereotactic biopsy. Grade III or IV gliomas were histologically confirmed in all cases, according to the 2016 WHO classification, and corresponded to adult type diffuse gliomas by the most recent 2021 WHO classification. Following surgery, all patients received concomitant radio-chemotherapy with temozolomide and a total dose of 60 Gy. The patients underwent radiotherapy using a linear accelerator.

For the purpose of this investigation, overall survival was considered to be from the date of the initial diagnosis to the date of the last clinical follow-up. The patients were divided into two groups based on overall survival, as we had noticed a bimodal distribution with a large central gap and divided the patients accordingly into short and long survival groups. The short survival group ($n = 39$) had an overall survival ≤ 596 days and the long survival group ($n = 10$) ≥ 924 days.

Patients' ages ranged from 28 to 78 years. The baseline MRI was performed before any treatment and the follow-up study 1–2 months after completed treatment.

All scans were obtained with a 1.5 T MR scanner (Magnetom Avanto; Siemens; Munich, Germany). The imaging included axial spin-echo (TR 550 ms, TE 8.7 ms, FOV 230 mm) or 3D gradient-echo (TR 1910 ms, TE 3.53 ms, FOV 256 mm) T1-weighted sequences pre- and post-contrast, axial T2-weighted sequence (TR 5000 ms, TE 96 ms, FOV 230 mm), axial FLAIR (TR 8000 ms, TE 92 ms, FOV 230 mm) and DWI/ADC maps. Echo-planar diffusion imaging was performed in the axial plane before contrast administration. Diffusion-weighted images were acquired using b values = 0 and 1000 s/mm² applied in the X, Y, and Z directions. ADC maps were calculated on a voxel-by-voxel basis with the software incorporated in the MRI unit.

All scans were analyzed with the software provided by the scanner manufacturer (Syngo.via; Siemens; Munich, Germany). Each MRI study was evaluated by a radiologist. Using a freehand volume of interest tool we outlined the margins of the enhancing lesion. Two region of interest (ROI) circles were placed adjacent to the enhancing area in a random distribution (approximately 2 mm away from the enhancing margin, within the signal abnormality on FLAIR images), one ROI at least 4 cm away from the enhancement in the ipsilateral normal-appearing white matter (NAWM) and an additional ROI in the contralateral NAWM in a symmetric fashion (Figure 1). The surface area of ROI circles was 0.4–0.5 cm² (Figure 1). The placement of ROIs was visually controlled between two time points to ensure consistency and to minimize potential variations. The visual control was implemented with the goal of placing the ROIs as identically as possible to the baseline MRI, to enhance the reliability and accuracy of our longitudinal assessments. The software calculated mean ADC values of the selected ROIs.

All statistical analyses were performed using IBM SPSS Statistics software version 20 (SPSS inc., Chicago, IL, USA). The differences between groups in ADC values were determined using a t -test. A p -value < 0.05 was considered statistically significant. A Spearman's rank correlation test was performed for assessment of the correlation between ADC values and survival, due to the fact that these variables do not follow a linear relationship. To compute the Spearman correlation coefficients, we assigned ranks to the ADC values and survival outcomes independently, and then calculated the correlation using these ranks.

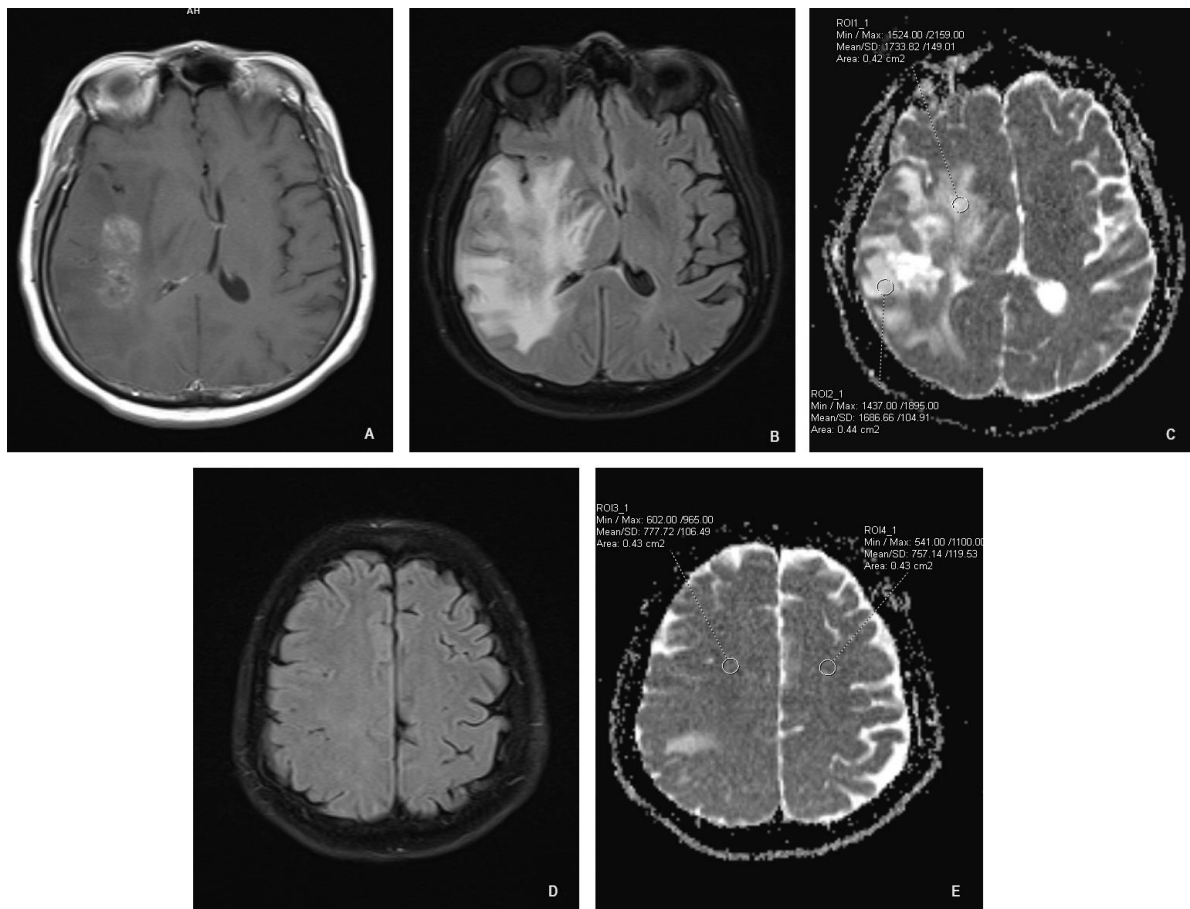

Figure 1. ROI placement. (A): T1 axial spin-echo showing the enhancing lesion; (B): axial FLAIR showing white matter hyperintensity adjacent to the enhancing lesion; (C): axial ADC map showing ROI placement adjacent to the enhancing lesion; (D): axial FLAIR showing normal-appearing white matter; (E): axial ADC at the same level as “D” showing ROI placement.

3. Results

The median overall survival was 228 days.

Mean ADC values at baseline and follow-up were higher adjacent to the enhancing lesion, as shown in Table 1.

Table 1. Mean apparent diffusion coefficient (ADC) values of all patients ($n = 49$) at baseline and follow-up.

	Baseline MRI (Mean \pm SD, 10^{-3} mm ² /s)	Follow-Up MRI (Mean \pm SD, 10^{-3} mm ² /s)
Adjacent to the enhancing lesion, 1st measurement	1.2504 \pm 0.3843	1.1292 \pm 0.3001
Adjacent to the enhancing lesion, 2nd measurement	1.2089 \pm 0.3720	1.1781 \pm 0.3242
Ipsilateral NAWM	0.7407 \pm 0.0738	0.7621 \pm 0.0854
Contralateral NAWM	0.7358 \pm 0.0663	0.7662 \pm 0.0827

The short survival group patients had lower mean ADC values adjacent to the enhancing lesion compared to the patients in the long survival group, both at baseline and follow-up. (Figures 2 and 3). There was a statistically significant difference in one of the two measurements adjacent to the enhancing lesion between the two groups: 0.3348 ($p = 0.013$) (Table 2). There were no statistically significant differences in ADC values between ipsilateral

and contralateral NAWM at baseline, -0.0404 ($p = 0.14$) and -0.0268 ($p = 0.279$), respectively. At the follow-up MRI there was a statistically significant difference in both ipsilateral and contralateral NAWM between the two groups, -0.0857 ($p = 0.004$) and -0.0607 ($p = 0.037$), respectively (Table 3).

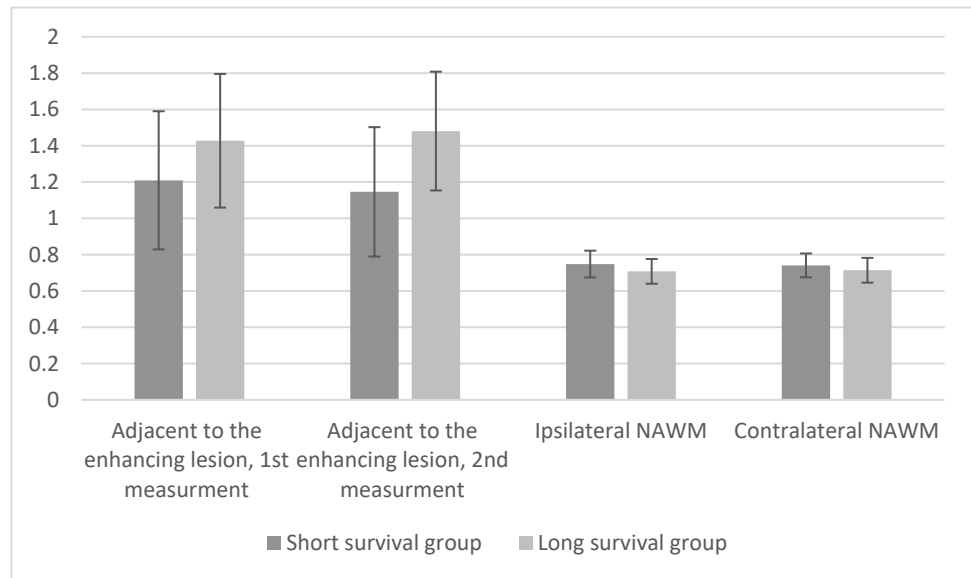

Figure 2. Mean ADC values for both groups at baseline.

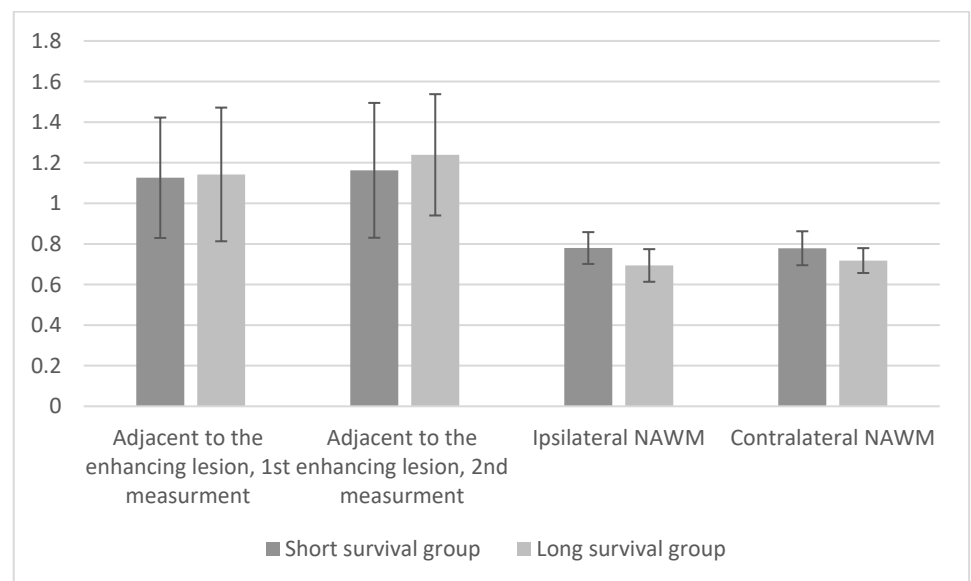

Figure 3. Mean ADC values for both groups at follow-up.

Table 2. Differences in mean ADC values between the groups at baseline.

	Short Survival Group (Mean, 10^{-3} mm ² /s)	Long Survival Group (Mean, 10^{-3} mm ² /s)	<i>p</i> -Value
Adjacent to the enhancing lesion, 1st measurement	1.2095	1.4726	0.1260
Adjacent to the enhancing lesion, 2nd measurement	1.1461	1.4809	0.0130
Ipsilateral NAWM	0.7482	0.7078	0.1400
Contralateral NAWM	0.7408	0.7140	0.2790

Table 3. Differences in mean ADC values between the groups at follow-up.

	Short Survival Group (Mean, 10^{-3} mm ² /s)	Long Survival Group (Mean, 10^{-3} mm ² /s)	<i>p</i> -Value
Adjacent to the enhancing lesion, 1st measurement	1.1258	1.1422	0.8800
Adjacent to the enhancing lesion, 2nd measurement	1.6252	1.2388	0.5130
Ipsilateral NAWM	0.7796	0.6938	0.0040
Contralateral NAWM	0.7786	0.7179	0.0370

The results showed no correlation between survival and ADC values adjacent to the enhancing lesion at the baseline or the follow-up. However, there was a weak negative correlation between survival and ADC values in ipsilateral and contralateral NAWM at the baseline with the correlation coefficient -0.328 ($p = 0.02$) and -0.302 ($p = 0.04$), respectively (Table 4). The correlation was stronger at the follow-up with the correlation coefficients -0.575 ($p = 0$) and -0.605 ($p = 0$) for ADC values in the ipsilateral and contralateral NAWM, respectively (Table 5).

Table 4. Correlation between overall survival and ADC values at baseline.

	Correlation Coefficient	<i>p</i> -Value
Adjacent to the enhancing lesion, 1st measurement	0.1740	0.2360
Adjacent to the enhancing lesion, 2nd measurement	0.1690	0.2500
Ipsilateral NAWM	-0.328	0.0230
Contralateral NAWM	-0.302	0.0370

Table 5. Correlation between overall survival and ADC values at follow-up.

	Correlation Coefficient	<i>p</i> -Value
Adjacent to the enhancing lesion, 1st measurement	-0.0030	0.9860
Adjacent to the enhancing lesion, 2nd measurement	0.0800	0.5840
Ipsilateral NAWM	-0.5750	0.0000
Contralateral NAWM	-0.6050	0.0000

4. Discussion

In our retrospective study, we wanted to test the hypothesis that the infiltrative growth pattern of gliomas leads to changes in the ADC values of white matter outside of the enhancing tumor mass and that these changes could serve as a prognostic biomarker for patient survival. Table 6 provides a summary of key findings from relevant studies on diffusion imaging in gliomas.

The results of our study showed that there was a statistically significant difference in ADC values adjacent to the enhancing mass between the patients stratified according to the survival times, which corresponds to the findings of Yazdani et al. [15]. Several other studies have also shown that lower diffusivity suggests a high-grade glioma, and higher ADC values are indicative of a low-grade glioma, which is in accordance with the more cellular areas exhibiting lower water mobility [13,17,18].

Additionally, our study found that the ADC values were lower both at baseline and follow-up in the regions immediately adjacent to the enhancing portion of the neoplasm in patients with poor survival times, which could be explained by higher cellularity and disrupted water proton mobility in these regions [13,17]. This association between tissue cellularity and ADC was evaluated by two meta analyses which provided a confirmation that ADC has an inverse correlation with cellularity in many primary tumors, including gliomas. The correlation ranged significantly in different tumors but was strong in

gliomas [19,20]. Farideh et al. also tested the ADC values in the edema surrounding the neoplasm to differentiate between high-grade and low-grade gliomas and found that the values were significantly lower in high-grade glioma patients, which is similar to our findings [21]. Various molecular markers such as IDH, MGMT promoter methylation, TP53 mutation, and EGFR amplification correlate with prognosis and treatment response. It has previously been shown that IDH wild-type gliomas have a worse prognosis than IDH mutant gliomas [22]. Research by Du et al. demonstrates significantly lower ADC values of IDH wild-type gliomas in comparison with IDH mutant gliomas [23]. These findings could explain the lower ADC values found adjacent to the enhancing tumor in patients with poor survival in our research. While previous studies have shown that perilesional ADC values can differentiate high-grade gliomas from normal tissue, they were not able to distinguish neoplastic tissue from the adjacent edema [24,25]. This represents a possible limitation of diffusivity measurements in the peritumoral region, as vasogenic edema is present in many cases. In this research, two ROIs were placed adjacent to the enhancing lesion. By placing ROIs randomly, we sought to enhance the generalizability of our findings and reduce the risk of sampling bias. This was also undertaken because the infiltrative pattern of glioma growth may not follow a predictable distribution. However only one measurement showed a statistically significant difference. This could be due to the small sample size and the heterogeneity of the peritumoral tissue, which is characterized by the coexistence of vasogenic edema, marked by the accumulation of fluid in the extracellular spaces of the brain, the infiltration of malignant cells, and molecular alterations of the parenchyma [26,27]. Furthermore, as previous authors have noted, manually placed ROIs have several disadvantages such as low intra-rater reliability [28]. Our study is unique in that it sought to determine whether patients with shorter survival times had changes in ADC values that could be indicative of more aggressive neoplasms infiltrating normal brain tissue at a microscopic level.

Horváth et al. found that ADC values of contralateral NAWM were higher in high-grade gliomas than in low-grade gliomas [16]. All of our patients had high-grade gliomas, but we also found that the patients with longer survival times had relatively lower diffusivity in both contralateral and ipsilateral NAWM, which could be due to different intrinsic neoplastic potential or less aggressive growth. The authors have suggested a breakdown of the blood-brain barrier resulting from tumor growth and possible tumor infiltration leading to those ADC changes [17,29,30]. The differences in ADC in the NAWM found in our research at follow-up are relatively small but statistically significant and could help differentiate patients with more aggressive gliomas and worse outcomes. Another study using biexponential diffusion analysis showed that the diffusion patterns in NAWM of patients with gliomas are similar to those in the clearly neoplastic tissue, suggesting infiltrative growth [31]. Studies that looked at other ways of proving diffuse glioma growth found significant decline of N-acetylaspartate (NAA) in the whole brain with MR spectroscopy in patients with newly diagnosed gliomas as well as in treated patients, which is also an indicator of diffuse tissue abnormalities that occur with glioma growth and infiltration of NAWM with malignant cells [29,32,33].

We found a weak negative correlation between survival and ADC values in NAWM both in the vicinity of the enhancing mass and on the contralateral side. This correlation was even stronger at the follow-up MRI. The observed changes in ADC values in NAWM may be due to vasogenic edema, as suggested by Horváth et al. [21]. Vasogenic edema refers to an accumulation of fluid in the extracellular spaces of the brain, occurring as a result of various pathological processes, including growth and infiltration of gliomas. The edema can alter the water proton mobility in the affected tissue and hence result in changes of ADC values, as seen in our study. The observed changes in ADC values in NAWM might suggest the presence of infiltrating glioma cells in otherwise apparently normal brain tissue on imaging studies, as suggested by Latini et al., who analyzed infiltration patterns of gliomas using electron microscopy and diffusion parameters [34]. Glioma cell invasion depends on the destruction of the extracellular matrix and the penetration of the

cells between normal brain structures, leading to the accumulation of vasogenic edema and an increase in ADC values, thus more aggressive gliomas might show a greater increase in ADC values in the NAWM due to their invasion [30,35].

It is important to note several limitations of our study, including a relatively small sample size and lack of molecular characterization of the gliomas, as well as the fact that not all patients underwent maximum surgical resection. An increased number of measurements with a wider variety of ROI sizes and automated methods for ROI definition could also provide more accurate diffusivity information. MR spectroscopy and perfusion were not conducted for all patients, as these imaging techniques were not included in the standard MR protocol. Consequently, the limited inclusion resulted in a relatively small sample size. Further research on ADC correlation with MR perfusion and spectroscopy in the NAWM is needed as these techniques could help differentiate more aggressive tumors. Additionally, various genetic mutations and epigenetic changes can alter the patterns of glioma growth and hence affect ADC values.

Table 6. Relevant ADC research, authors, main findings, and conclusions.

Author	Important Results	Conclusions
Zulfiqar M, et al. (2013) [3]	Inverse correlation between ADC values measured within astrocytomas and survival	Lower ADC values are associated with a worse prognosis in malignant astrocytomas, independent of tumor grade
Yazdani M, et al. (2018) [15]	Significantly lower ADC values in the NAWM surrounding high-grade glioma than low-grade glioma	Perilesional ADC values are useful in preoperative evaluation for glioma grade
Horváth A, et al. (2015) [16]	Significantly elevated ADC values in the NAWM of glioma patients compared to control subjects	Higher diffusion in normal-appearing white matter of brain tumor patients may indicate tumor infiltration
Surov A, et al. (2017) [19]	Strong negative correlation between cellularity and ADC values in gliomas	ADC and cellularity correlation varies among different tumors
Chen L, et al. (2013) [20]	Strong negative correlation between the ADC and tumor cellularity, particularly in the brain	Meta-analysis confirms a correlation between ADC and tumor cellularity in patients
Momeni F, et al. (2021) [21]	Significantly lower ADC values at tumor center and edema and in patients with high-grade gliomas than those with low-grade gliomas	ADC values can help differentiate between low- and high-grade gliomas in the tumor itself and the surrounding edema
Catalaa I, et al. (2006) [24]	Minimal ADC values in the peritumoral tissue are lower in high-grade glioma than in low-grade glioma patients	Multi-modal imaging provides valuable information for newly diagnosed cerebral gliomas
Castillo M, et al. (2001) [24]	Significant differences in ADC between high-grade gliomas and low-grade gliomas. Considerable overlap between ADC values in high-grade gliomas, edema and NAWM	ADC values helped to distinguish high-grade glioma from normal tissue but could not be used to separate high-grade glioma from surrounding edema
Horváth A, et al. (2016) [31]	ADC values were significantly higher in the NAWM of glioma patients compared to controls.	Globally altered diffusion parameters suggest the presence of global vasogenic edema in the NAWM of glioma patients. Alternatively, some tumor infiltration might contribute to diffusion abnormalities in the NAWM, especially in the tumor-affected hemisphere.

5. Conclusions

In conclusion, our study provides a valuable insight into the correlation between NAWM diffusivity and survival in patients with gliomas. Although more research is needed, our results suggest that ADC values in NAWM could serve as a prognostic

biomarker in these patients. Further studies with larger sample sizes and molecular characterization of the neoplasms are needed to confirm these findings and improve our understanding of glioma growth, ultimately providing better patient care.

Author Contributions: Conceptualization, K.D.; Methodology, M.B. and K.D.; Formal Analysis, Ž.B.; Investigation M.B., D.Č. and K.D.; Writing—original draft, M.B.; Writing—Review & Editing, Z.R. and K.D. All authors have read and agreed to the published version of the manuscript.

Funding: This research received no external funding.

Institutional Review Board Statement: The study was conducted in accordance with the Declaration of Helsinki, and approved by the Ethics Committee of University Hospital Split, Croatia, (protocol code: 520-03/23-01/02, approval date 4 January 2023).

Informed Consent Statement: Patient consent was waived as the subjects couldn't be identified in the research, ensuring their confidentiality and privacy.

Data Availability Statement: The data presented in this study are available on request from the corresponding author.

Conflicts of Interest: The authors declare no conflicts of interest.

References

- Ostrom, Q.T.; Cioffi, G.; Waite, K.; Kruchko, C.; Barnholtz-Sloan, J.S. CBTRUS statistical report: Primary Brain and other central nervous system tumors diagnosed in the United States in 2014–2018. *Neuro-Oncology* **2021**, *23* (Suppl. S3), iii1–iii105. [\[CrossRef\]](#)
- Ellingson, B.M.; Sahebjam, S.; Kim, H.J.; Pope, W.B.; Harris, R.J.; Woodworth, D.C.; Lai, A.; Nghiemphu, P.L.; Mason, W.P.; Cloughesy, T.F. Pretreatment ADC Histogram Analysis is a predictive imaging biomarker for bevacizumab treatment but not chemotherapy in recurrent glioblastoma. *Am. J. Neuroradiol.* **2013**, *35*, 673–679. [\[CrossRef\]](#)
- Zulfiqar, M.; Yousem, D.M.; Lai, H. ADC values and prognosis of malignant astrocytomas: Does lower ADC predict a worse prognosis independent of grade of tumor?—A meta-analysis. *Am. J. Roentgenol.* **2013**, *200*, 624–629. [\[CrossRef\]](#)
- Weller, M.; van den Bent, M.; Preusser, M.; Le Rhun, E.; Tonn, J.C.; Minniti, G.; Bendszus, M.; Balana, C.; Chinot, O.; Dirven, L.; et al. EANO guidelines on the diagnosis and treatment of diffuse gliomas of adulthood. *Nat. Rev. Clin. Oncol.* **2020**, *18*, 170–186. [\[CrossRef\]](#) [\[PubMed\]](#)
- Grabowski, M.M.; Recinos, P.F.; Nowacki, A.S.; Schroeder, J.L.; Angelov, L.; Barnett, G.H.; Vogelbaum, M.A. Residual tumor volume versus extent of resection: Predictors of survival after surgery for glioblastoma. *J. Neurosurg.* **2014**, *121*, 1115–1123. [\[CrossRef\]](#)
- Molinaro, A.M.; Hervey-Jumper, S.; Morshed, R.A.; Young, J.; Han, S.J.; Chunduru, P.; Zhang, Y.; Phillips, J.J.; Shai, A.; Lafontaine, M.; et al. Association of maximal extent of resection of contrast-enhanced and non-contrast-enhanced tumor with survival within molecular subgroups of patients with newly diagnosed glioblastoma. *JAMA Oncol.* **2020**, *6*, 495. [\[CrossRef\]](#) [\[PubMed\]](#)
- Walker, M.D.; Alexander, E.; Hunt, W.E.; MacCarty, C.S.; Mahaley, M.S.; Mealey, J.; Norrell, H.A.; Owens, G.; Ransohoff, J.; Wilson, C.B.; et al. Evaluation of BCNU and/or radiotherapy in the treatment of anaplastic gliomas. *J. Neurosurg.* **1978**, *49*, 333–343. [\[CrossRef\]](#) [\[PubMed\]](#)
- Stupp, R.; Mason, W.P.; Van Den Bent, M.J.; Weller, M.; Fisher, B.; Taphoorn, M.J.; Belanger, K.; Brandes, A.A.; Marosi, C.; Bogdahn, U.; et al. Radiotherapy plus concomitant and adjuvant temozolomide for glioblastoma. *N. Engl. J. Med.* **2005**, *352*, 987–996. [\[CrossRef\]](#) [\[PubMed\]](#)
- Claes, A.; Idema, A.J.; Wesseling, P. Diffuse glioma growth: A guerilla war. *Acta Neuropathol.* **2007**, *114*, 443–458. [\[CrossRef\]](#) [\[PubMed\]](#)
- Xiong, L.; Wang, F.; Qi Xie, X. Advanced treatment in high-grade gliomas. *JBUON* **2019**, *24*, 424–430.
- Ellingson, B.M.; Wen, P.Y.; Cloughesy, T.F. Modified criteria for radiographic response assessment in glioblastoma clinical trials. *Neurotherapeutics* **2017**, *14*, 307–320. [\[CrossRef\]](#) [\[PubMed\]](#)
- Maier, S.E.; Sun, Y.; Mulkern, R.V. Diffusion Imaging of brain tumors. *NMR Biomed.* **2010**, *23*, 849–864. [\[CrossRef\]](#)
- Murakami, R.; Sugahara, T.; Nakamura, H.; Hirai, T.; Kitajima, M.; Hayashida, Y.; Baba, Y.; Oya, N.; Kuratsu, J.I.; Yamashita, Y. Malignant supratentorial astrocytoma treated with postoperative radiation therapy: Prognostic value of pretreatment quantitative diffusion-weighted mr imaging. *Radiology* **2007**, *243*, 493–499. [\[CrossRef\]](#) [\[PubMed\]](#)
- Baliyan, V.; Das, C.J.; Sharma, R.; Gupta, A.K. Diffusion Weighted Imaging: Technique and Applications. *World J. Radiol.* **2016**, *8*, 785. [\[CrossRef\]](#)
- Yazdani, M.; Rumboldt, Z.; Tabesh, A.; Giglio, P.; Schiarelli, C.; Morgan, P.S.; Spampinato, M.V. Perilesional apparent diffusion coefficient in the preoperative evaluation of glioma grade. *Clin. Imaging* **2018**, *52*, 88–94. [\[CrossRef\]](#) [\[PubMed\]](#)
- Horváth, A.; Perlaki, G.; Tóth, A.; Orsi, G.; Nagy, S.; Dóczi, T.; Horváth, Z.; Bogner, P. Increased diffusion in the normal appearing white matter of brain tumor patients: Is this just tumor infiltration? *J. Neuro-Oncol.* **2015**, *127*, 83–90. [\[CrossRef\]](#)

17. Guo, A.C.; Cummings, T.J.; Dash, R.C.; Provenzale, J.M. Lymphomas and high-grade astrocytomas: Comparison of water diffusibility and histologic characteristics. *Radiology* **2002**, *224*, 177–183. [[CrossRef](#)] [[PubMed](#)]
18. Server, A.; Kulle, B.; Gadmar, Ø.B.; Josefsen, R.; Kumar, T.; Nakstad, P.H. Measurements of diagnostic examination performance using quantitative apparent diffusion coefficient and Proton MR spectroscopic imaging in the preoperative evaluation of tumor grade in cerebral gliomas. *Eur. J. Radiol.* **2011**, *80*, 462–470. [[CrossRef](#)]
19. Surov, A.; Meyer, H.J.; Wienke, A. Correlation between apparent diffusion coefficient (ADC) and cellularity is different in several tumors: A meta-analysis. *Oncotarget* **2017**, *8*, 59492–59499. [[CrossRef](#)]
20. Chen, L.; Liu, M.; Bao, J.; Xia, Y.; Zhang, J.; Zhang, L.; Huang, X.; Wang, J. The correlation between apparent diffusion coefficient and tumor cellularity in patients: A meta-analysis. *PLoS ONE* **2013**, *8*, e79008. [[CrossRef](#)]
21. Momeni, F.; Abedi-Firouzjah, R.; Farshidfar, Z.; Taleinezhad, N.; Ansari, L.; Razmkon, A.; Banaei, A.; Mehdizadeh, A. Differentiating between low- and high-grade glioma tumors measuring apparent diffusion coefficient values in various regions of the brain. *Oman Med. J.* **2021**, *36*, e251. [[CrossRef](#)]
22. Nobusawa, S.; Watanabe, T.; Kleihues, P.; Ohgaki, H. IDH1 mutations as molecular signature and predictive factor of secondary glioblastomas. *Clin. Cancer Res.* **2009**, *15*, 6002–6007. [[CrossRef](#)]
23. Du, N.; Zhou, X.; Mao, R.; Shu, W.; Xiao, L.; Ye, Y.; Xu, X.; Shen, Y.; Lin, G.; Fang, X.; et al. Preoperative and noninvasive prediction of gliomas histopathological grades and IDH molecular types using multiple MRI characteristics. *Front. Oncol.* **2022**, *12*, 873839. [[CrossRef](#)] [[PubMed](#)]
24. Catalaa, I.; Henry, R.; Dillon, W.P.; Graves, E.E.; McKnight, T.R.; Lu, Y.; Vigneron, D.B.; Nelson, S.J. Perfusion, diffusion and spectroscopy values in newly diagnosed cerebral gliomas. *NMR Biomed.* **2006**, *19*, 463–475. [[CrossRef](#)] [[PubMed](#)]
25. Castillo, M.; Smith, J.K.; Kwock, L.; Wilber, K. Apparent diffusion coefficients in the evaluation of high-grade cerebral gliomas. *Am. J. Neuroradiol.* **2001**, *22*, 60–64. [[PubMed](#)]
26. Lemée, J.-M.; Clavreul, A.; Menei, P. Intratumoral heterogeneity in glioblastoma: Don't forget the Peritumoral Brain Zone. *Neuro-Oncology* **2015**, *17*, 1322–1332. [[CrossRef](#)] [[PubMed](#)]
27. Giambra, M.; Di Cristofori, A.; Valtorta, S.; Manfredi, R.; Bigioger, V.; Basso, G.; Moresco, R.M.; Giussani, C.; Bentivegna, A. The peritumoral brain zone in glioblastoma: Where we are and where we are going. *J. Neurosci. Res.* **2022**, *101*, 199–216. [[CrossRef](#)] [[PubMed](#)]
28. Mueller, B.A.; Lim, K.O.; Hemmy, L.; Camchong, J. Diffusion MRI and its Role in Neuropsychology. *Neuropsychol. Rev.* **2015**, *25*, 250–271. [[CrossRef](#)] [[PubMed](#)]
29. Inglese, M.; Brown, S.; Johnson, G.; Law, M.; Knopp, E.; Gonen, O. Whole-brain N-acetylaspartate spectroscopy and diffusion tensor imaging in patients with newly diagnosed gliomas: A preliminary study. *AJNR Am. J. Neuroradiol.* **2006**, *27*, 2137–2140.
30. Kallenberg, K.; Goldmann, T.; Menke, J.; Strik, H.; Bock, H.C.; Mohr, A.; Buhk, J.H.; Frahm, J.; Dechent, P.; Knauth, M. Abnormalities in the normal appearing white matter of the cerebral hemisphere contralateral to a malignant brain tumor detected by diffusion tensor imaging. *Folia Neuropathol.* **2014**, *3*, 226–233. [[CrossRef](#)]
31. Horváth, A.; Perlaki, G.; Tóth, A.; Orsi, G.; Nagy, S.; Dóczi, T.; Horváth, Z.; Bogner, P. Biexponential diffusion alterations in the normal-appearing white matter of glioma patients might indicate the presence of global vasogenic edema. *J. Magn. Reson. Imaging* **2016**, *44*, 633–641. [[CrossRef](#)] [[PubMed](#)]
32. Cohen, B.A.; Knopp, E.A.; Rusinek, H.; Babb, J.S.; Zagzag, D.; Gonen, O. Assessing global invasion of newly diagnosed glial tumors with whole-brain proton MR spectroscopy. *AJNR Am. J. Neuroradiol.* **2005**, *26*, 2170–2177. [[PubMed](#)]
33. Giese, A.; Bjerkvig, R.; Berens, M.E.; Westphal, M. Cost of migration: Invasion of malignant gliomas and implications for treatment. *J. Clin. Oncol.* **2003**, *21*, 1624–1636. [[CrossRef](#)] [[PubMed](#)]
34. Latini, F.; Fahlström, M.; Beháňová, A.; Sintorn, I.M.; Hodik, M.; Staxäng, K.; Ryttefors, M. The link between gliomas infiltration and white matter architecture investigated with electron microscopy and diffusion tensor imaging. *NeuroImage Clin.* **2021**, *31*, 102735. [[CrossRef](#)]
35. Bølge Tysnes, B.; Mahesparan, R. Biological mechanisms of glioma invasion and potential therapeutic targets. *J. Neuro-Oncol.* **2001**, *53*, 129–147. [[CrossRef](#)]

Disclaimer/Publisher's Note: The statements, opinions and data contained in all publications are solely those of the individual author(s) and contributor(s) and not of MDPI and/or the editor(s). MDPI and/or the editor(s) disclaim responsibility for any injury to people or property resulting from any ideas, methods, instructions or products referred to in the content.