

Childhood supratentorial ependymomas with fusion: an entity with characteristic clinical, radiological, cytogenetic and histopathological features

Andrieuolo, Felipe; Varlet, Pascale; Tauziède-Espariat, Arnault; Jünger, Stephanie T.; Dörner, Evelyn; Dreschmann, Verena; Kuchelmeister, Klaus; Waha, Andreas; Haberler, Christine; Slavc, Irene; ...

Source / Izvornik: **Brain Pathology**, 2019, 29, 205 - 216

Journal article, Published version

Rad u časopisu, Objavljena verzija rada (izdavačev PDF)

<https://doi.org/10.1111/bpa.12659>

Permanent link / Trajna poveznica: <https://um.nsk.hr/um:nbn:hr:184:592296>

Rights / Prava: [Attribution-NonCommercial-NoDerivatives 4.0 International](#)/[Imenovanje-Nekomercijalno-Bez prerada 4.0 međunarodna](#)

Download date / Datum preuzimanja: **2024-07-12**




Repository / Repozitorij:

[Repository of the University of Rijeka, Faculty of Medicine - FMRI Repository](#)



RESEARCH ARTICLE

Childhood supratentorial ependymomas with *YAP1-MAMLD1* fusion: an entity with characteristic clinical, radiological, cytogenetic and histopathological features

Felipe Andreiuolo^{1,*} , Pascale Varlet², Arnault Tauziède-Espariat², Stephanie T. Jünger¹, Evelyn Dörner¹, Verena Dreschmann¹, Klaus Kuchelmeister¹, Andreas Waha¹, Christine Haberler³, Irene Slavc⁴, Selim Corbacioglu⁵, Markus J. Riemenschneider⁶, Alfred Leipold⁷, Thomas Rüdiger⁸, Dieter Körholz⁹, Till Acker¹⁰, Alexandra Russo¹¹, Jörg Faber¹¹, Clemens Sommer¹², Sven Armbrust¹³, Martina Rose¹⁴, Bernhard Erdlenbruch¹⁴, Volkmar H. Hans¹⁵, Benedikt Bernbeck¹⁶, Dominik Schneider¹⁶, Johann Lorenzen¹⁷, Martin Ebinger¹⁸, Rupert Handgretinger¹⁸, Manuela Neumann¹⁹, Miriam van Buihren²⁰, Marco Prinz²¹, Jelena Roganovic²², Antonia Jakovcevic²³, Sung-Hye Park²⁴, Jacques Grill²⁵, Stéphanie Puget²⁶, Martina Messing-Jünger²⁷, Harald Reinhard²⁸, Markus Bergmann²⁹, Elke Hattingen³⁰, Torsten Pietsch^{1,*}

¹ Institute of Neuropathology, University of Bonn Medical Center, Bonn, Germany.

² Department of Neuropathology, Sainte-Anne Hospital and Paris Descartes University, Paris, France.

³ Institute of Neurology, Medical University of Vienna, Vienna, Austria.

⁴ Department of Pediatrics and Adolescent Medicine, Medical University of Vienna, Vienna, Austria.

⁵ Department of Hematology, Oncology and Stem Cell Transplantation, University Children's Hospital, Regensburg, Regensburg, Germany.

⁶ Department of Neuropathology, Regensburg University Hospital, Regensburg, Germany.

⁷ Children's Hospital Karlsruhe, Karlsruhe, Germany.

⁸ Institute of Pathology, Hospital Karlsruhe, Karlsruhe, Germany.

⁹ Division of Pediatric Hematology and Oncology, Department of Pediatrics, Justus-Liebig University of Giessen, Giessen, Germany.

¹⁰ Institute of Neuropathology, University of Giessen, Giessen, Germany.

¹¹ Section of Pediatric Oncology, Children's Hospital, University Medical Center, Johannes Gutenberg University Mainz, Mainz, Germany.

¹² Institute of Neuropathology, University Medical Center, Johannes Gutenberg University Mainz, Mainz, Germany.

¹³ Department of Pediatrics and Adolescent Medicine, Dietrich-Bonhoeffer Hospital, Neubrandenburg, Germany.

¹⁴ University Hospital for Children and Adolescents, Johannes Wesling Hospital Minden, Ruhr University Hospital, Bochum, Germany.

¹⁵ Department of Neuropathology, Evangelisches Krankenhaus Bielefeld GmbH, Bielefeld, Germany.

¹⁶ Clinic of Pediatrics, Klinikum Dortmund, Dortmund, Germany.

¹⁷ Department of Pathology, Klinikum Dortmund, Dortmund, Germany.

¹⁸ Department of General Pediatrics, Hematology/Oncology, University Children's Hospital, Tuebingen, Germany.

¹⁹ Department of Neuropathology, University Hospital of Tuebingen, Tuebingen, Germany.

²⁰ Department of Pediatric Hematology and Oncology, Center for Pediatrics, Medical Center-University of Freiburg, Faculty of Medicine, University of Freiburg, Freiburg, Germany.

²¹ Institute of Neuropathology, Medical Faculty, University of Freiburg, Freiburg, Germany.

²² Department of Pediatrics, Clinical Hospital Center Rijeka, School of Medicine Rijeka, Rijeka, Croatia.

²³ Department of Pathology, University Hospital Center Zagreb, School of Medicine, Zagreb, Croatia.

²⁴ Department of Pathology, Seoul National University Hospital, College of Medicine, Seoul, Republic of Korea.

²⁵ Pediatric and Adolescent Oncology and Unite Mixte de Recherche 8203 du Centre National de la Recherche Scientifique, Gustave Roussy, Paris-Saclay University, Villejuif, France.

²⁶ Department of Neurosurgery, Necker Enfants-Malades Hospital and Paris Descartes University, Paris, France.

²⁷ Department of Pediatric Neurosurgery, Children's Hospital St. Augustin, Sankt Augustin, Germany.

²⁸ Department of Pediatric Oncology, Children's Hospital St. Augustin, Sankt Augustin, Germany.

²⁹ Institute of Clinical Neuropathology, Bremen-Mitte Medical Center, Bremen, Germany.

³⁰ Neuroradiology, Department of Radiology, University of Bonn Medical Center, Bonn, Germany.

Keywords

childhood, ependymoma, supratentorial, *YAP1-MAMLD1* fusion

Corresponding authors:

Felipe Andreiuolo and Torsten Pietsch,
Department of Neuropathology, University
of Bonn Medical Center, Sigmund-
Freud-Straße 25, 53105 Bonn, Germany

Abstract

Ependymoma with *YAP1-MAMLD1* fusion is a rare, recently described supratentorial neoplasm of childhood, with few cases published so far. We report on 15 pediatric patients with ependymomas carrying *YAP1-MAMLD1* fusions, with their characteristic histopathology, immunophenotype and molecular/cytogenetic, radiological and clinical features. The *YAP1-MAMLD1* fusion was documented by RT-PCR/Sanger sequencing, and tumor genomes were studied by molecular inversion probe (MIP) analysis. Significant copy number alterations were identified by GISTIC

(E-mail: felipe.andreiuolo@ukbonn.de;
t.pietsch@uni-bonn.de)

Received 2 August 2018
Revised 16 September 2018
Accepted 17 September 2018
Published Online Article Accepted
23 September 2018

doi:10.1111/bpa.12659

(Genomic Identification of Significant Targets in Cancer) analysis. All cases showed similar histopathological features including areas of high cellularity, presence of perivascular pseudo-rosettes, small to medium-sized nuclei with characteristic granular chromatin and strikingly abundant cells with dot-like cytoplasmic expression of epithelial membrane antigen. Eleven cases presented features of anaplasia, corresponding to WHO grade III. MRI showed large supratentorial multinodular tumors with cystic components, heterogeneous contrast enhancement, located in the ventricular or periventricular region. One of two variants of *YAP1-MAMLD1* fusions was detected in all cases. The MIP genome profiles showed balanced profiles, with focal alterations of the *YAP1* locus at 11q22.1–11q21.2 (7/14), *MAMLD1* locus (Xp28) (10/14) and losses of chromosome arm 22q (5/14). Most patients were female (13/15) and younger than 3 years at diagnosis (12/15; median age, 8.2 months). Apart from one patient who died during surgery, all patients are alive without evidence of disease progression after receiving different treatment protocols, three without postoperative further treatment (median follow-up, 4.84 years). In this to date, largest series of ependymomas with *YAP1-MAMLD1* fusions we show that they harbor characteristic histopathological, cytogenetic and imaging features, occur mostly in young girls under 3 years and are associated with good outcome. Therefore, this genetically defined neoplasm should be considered a distinct disease entity. The diagnosis should be confirmed by demonstration of the specific fusion. Further studies on large collaborative series are warranted to confirm our findings.

INTRODUCTION

Supratentorial ependymomas are heterogeneous from clinical, molecular and morphological perspectives. In 2014, two studies independently reported on recurrent *C11orf95-RELA* fusions as the most frequent recurrent genetic alteration in supratentorial ependymomas of childhood, occurring in more than 70% of cases (20,21). *RELA* fusion-positive ependymoma has already been included in the last amendment of the WHO classification of brain tumors as a novel, genetically defined disease entity (11). Most *RELA* fusion-positive ependymomas have a characteristic morphological aspect, often displaying clear cells and branching capillaries, although some pleomorphic tumors can also be seen in this group (4). *RELA* fusions have been shown to be oncogenic by activation of the NF κ B pathway. The tumors can be well detected by demonstration of the fusion or by immunohistochemistry for pathological accumulation of p65 RelA protein in the nucleus (4,6,21).

Recently, a tumor with fusion of *YAP1* and *MAMLD1* genes in a female infant with supratentorial ependymoma was described (20). Another publication identified a group of tumors with characteristic methylation profiles and frequent copy number alterations in chromosome 11 at the *YAP1* locus (9/13) and almost exclusive location in the supratentorial compartment (one lesion was identified in the posterior fossa) (18). The authors sequenced seven of these tumors, confirmed the presence of a *YAP1-MAMLD1* fusion in six; one case carried a fusion of *YAP1* and an uncharacterized gene, *FAM118B*. *YAP1-MAMLD1* fusion transcripts contained exons 1–5 or 1–6 (out of 9) of the *YAP1* in frame fused to exons 2–7 or 3–7 of the *MAMLD1* gene. In the same study no *YAP1* fusion was identified by RNA sequencing in 48 additional ependymal tumors from other epigenetically defined ependymoma subgroups

of the posterior fossa (PF) or the supratentorial (ST) region. Tumors in the YAP subgroup occurred mainly in young children, and predominantly female patients. There were both WHO grade II and III tumors in this group, according to the WHO tumor classification guidelines. From 10 patients with clinical follow-up data available, only two patients had tumor progression and overall survival (OS) was 100% at 5 years (18). A recent study showed that three ependymoma with *YAP1-MAMLD1* fusions have characteristic superenhancer-associated gene profiles, distinct from other types of ependymoma (12).

YES-associated protein 1 (*YAP1*) is one of the main downstream effectors of the Hippo signaling pathway, a tumor suppressor pathway implicated in organ size control but which is also deregulated in different types of cancer such as ovarian carcinoma, non-small cell lung carcinoma, esophageal squamous cell carcinoma and hepatocellular carcinoma, and also associated with metastatic potential in breast carcinoma and melanoma among others (2,8). *YAP1* has shown to promote resistance to RAF and MEK targeted therapies in melanoma and lung cancer cells (9). Furthermore, *YAP1* can act as a coactivator, for instance, as an effector of the alternative Wnt signaling or also regulator of the canonical Wnt/ β -catenin pathways (19). *YAP1* has shown to be a target of Wnt/ β -catenin in colon cancer cells, and promotes glioma cell proliferation through β -catenin activation (7,23). Characteristic fusions between *YAP1* and *Transcription Factor Binding to IGHM Enhancer 3 (TFE3)* have been described in epithelioid hemangioendotheliomas (1). *YAP1* amplifications have also been identified in several types of cancer including some medulloblastomas with Sonic hedgehog activation (10). *Mamld1* (mastermind-like domain containing 1) is a member of the mastermind-like proteins, which are important regulators of transcriptional events in Notch signaling and

other signal transduction pathways including MEF2C (muscle differentiation and myopathies), p53 tumor suppressor and β -catenin/WNT pathways (colon carcinoma) (5,14). Few human diseases have been specifically associated with *MAMLD1* mutations/polymorphisms, most notably disorders of sexual development (16).

At present, few clinical, histopathological and genetic data are available on ependymomas with *YAP1-MAMLD1* fusions, and although no population-based study has addressed the issue so far, this disease seems to be rare. To our knowledge, only the single case originally reported by Parker and coworkers, the 13 cases from a cohort including 122 supratentorial ependymomas and one additional case in an adult patient have been published so far (13,18,20).

The aim of the present study was to define clinical, molecular and morphological characteristics in a cohort of patients with *YAP1-MAMLD1*-fused ependymomas.

MATERIALS AND METHODS

Fifteen cases of *YAP1-MAMLD1* ependymomas were retrieved from the archives of the DGNN Reference Center for Brain Tumors at the Institute of Neuropathology at the University of Bonn, Ste Anne/Necker Hospitals in Paris, University of Vienna and Seoul National University Children's hospital. The cases were identified by retrospective evaluation of supratentorial ependymomas of childhood and adolescents (0–21 years) and subsequent exclusion of *RELA*-related ependymomas; residual cases were checked for the presence of *YAP1-MAMLD1* fusions. Ependymomas with *YAP1-MAMLD1* fusions correspond to approximately 4% of all supratentorial ependymomas in the age range of 0–14 years in the series of the DGNN brain tumor reference center, which covers all newly diagnosed pediatric brain tumors in Germany in a population-based fashion. Retrospective histological re-review and neuropathological classification were performed according to the recently revised 2016 WHO classification of tumors of the CNS (11).

Preoperative MRI scans and clinical data were collected including information on extent of surgery and postoperative treatment. Kaplan–Meier survival plots were derived from event-free survival (EFS) and overall survival (OS) data using Sigma-Plot 12.5 (Systat, Erkrath, Germany) software package.

Immunohistochemistry

Immunohistochemical (IHC) analysis was performed using standard protocols on an automated Ventana Benchmark XT immunostaining system (Roche-Ventana, Darmstadt, Germany). We used primary antibodies against glial fibrillary acidic protein (GFAP; rabbit polyclonal, Agilent/Dako, Glostrup, Denmark), microtubule-associated protein 2 (Map2; mouse monoclonal (HM-2), Sigma-Aldrich, St. Louis, MO, USA), p53 protein (mouse monoclonal (DO-7), Agilent/Dako, Glostrup, Denmark), Olig-2 (goat polyclonal, R&D Systems, Abingdon, UK), epithelial membrane antigen (mouse monoclonal (E-29), Agilent/Dako, Glostrup,

Denmark), p65 RelA (rabbit monoclonal (D14E12), Cell signaling, Danvers, U.S.A.), LICAM (mouse monoclonal, (UJ127.11), Sigma–Aldrich, St Louis, MO, USA), Claudin-1 (mouse monoclonal (ab56417), Abcam, Cambridge, UK), Ki67 (mouse monoclonal (Ki-67P), Dianova, Hamburg, Germany), phospho-histone-3 (rabbit polyclonal, Bioclore Medical, Hague, Netherlands) and NF (mouse monoclonal (2F11), Agilent/Dako).

Electron microscopy

One case could be studied by electron microscopy. One small fragment of formalin-fixed, paraffin-embedded material was postfixated and processed for electron microscopy as described. The sections were examined with an electron microscope (Zeiss, EM10) (24).

Reverse-transcription PCR for *YAP1-MAMLD1* fusion mRNA

PCR was performed on total RNA extracted from formalin-fixed, paraffin-embedded (FFPE) material as previously described (21). Total RNA from 15 tumor samples was extracted from FFPE tissue using the AllPrep DNA/RNA FFPE Kit from Qiagen (Hilden, Germany), according to the manufacturer's instructions. 100–500 nanograms of RNA (as measured by 260-nm extinction) were then reverse-transcribed using the Superscript III First-Strand Synthesis System for RT-PCR (Invitrogen/ThermoFisher, Waltham, MA, USA) and random primers. PCR of cDNA was performed with the following primers: The forward primer was located in exon 5 of *YAP1* 5'-AACTGCAGATGGAGAAGGAG-3', the reverse primers in exon 2 of *MAMLD1* R1, 5'-TGTCTGGAACTGGAAGTGG-3' and R2, 5'-GTGACATCTTCAAGGCAAGG-3' resulting in products sized 227 base pairs (R1) and 282 base pairs (R2) in the case of a *YAP1*-exon 6/*MAMLD1*-exon 2 fusion and 105 bp (R1) and 160 bp (R2) in the case of a *YAP1*-exon 5/*MAMLD1*-exon 3. PCR was performed according to the following parameters: denaturation 94°C for 30 s, annealing temperature 60°C, for 30-s elongation, 72°C for 30 s, 50 cycles. The generated PCR fragments were analyzed on a 2% agarose gel. PCR products were visualized and documented on a Gel Doc 1000 system (Bio-Rad, Düsseldorf, Germany). The PCR purification kit from Qiagen (Hilden, Germany) was used for purifying PCR products. Direct Sanger sequencing reactions were performed in duplicate (forward and reverse; Eurofins MWG Operon, Ebersberg, Germany).

Molecular inversion probe analysis

To identify genomic copy number gains and losses a molecular inversion probe (MIP) assay (OncoScan Version 3; Affymetrix, Santa Clara, CA, USA) was used. MIP assay of 15 supratentorial ependymoma samples was performed as previously described, using 80-ng DNA from each case (22). The raw MIP data file was analyzed with

Nexus Copy Number 7.0 Discovery Edition software (BioDiscovery, El Segundo, CA, USA). BioDiscovery's SNP-FASST2 segmentation algorithm was used to make copy number and loss of heterozygosity calls. Genomic Identification of Significant Targets in Cancer (GISTIC) analysis was used to distinguish significant chromosomal aberrations from random background (3).

FISH

FISH study was performed on interphase nuclei according to the standard procedures and the manufacturer's instructions. Break-apart fluorescent FISH of the *YAP1* locus was performed using the Dual Color *YAP1* Break Apart probe (Empire Genomics, New York City, NY, USA). Signals were scored in at least 100 nonoverlapping intact interphase nuclei per case. FISH for gene rearrangement was considered positive if at least 20% of analyzed cells showed a split of at least one set of red and green signals or an isolated (red or green) signal. Results were recorded using a DM600 imaging fluorescence microscope (Leica Biosystems, Richmond, IL, USA) fitted with appropriate filters, a CCD camera and digital imaging software from Leica (Cytovision, v7.4).

RESULTS

Imaging features

We were able to retrieve preoperative MRI data for 10 patients. Main findings in imaging are summarized in supplementary Table S1 and depicted in Figure 1. All tumors analyzed were large at presentation with prominent cystic components. Location was intraventricular/paraventricular in nine patients and paraventricular in one patient. The solid component showed a multinodular pattern and radiological signs of hemorrhage were present. All tumors showed heterogeneous contrast enhancement. Most tumors were isointense on T1 and T2 images, compared to cerebral cortex. Peritumoral edema was variable.

Histopathological analysis

Main histopathological features are depicted in Figures 2 and 3 and are summarized in Supplementary Table S2. All tumors showed remarkable morphological similarity. Cellularity was moderate to high, and perivascular pseudorosettes were observed in all cases (Figure 2a,b). Tumor cell nuclei were of small to medium size. Nuclear contours were often not exclusively round. Twelve cases displayed

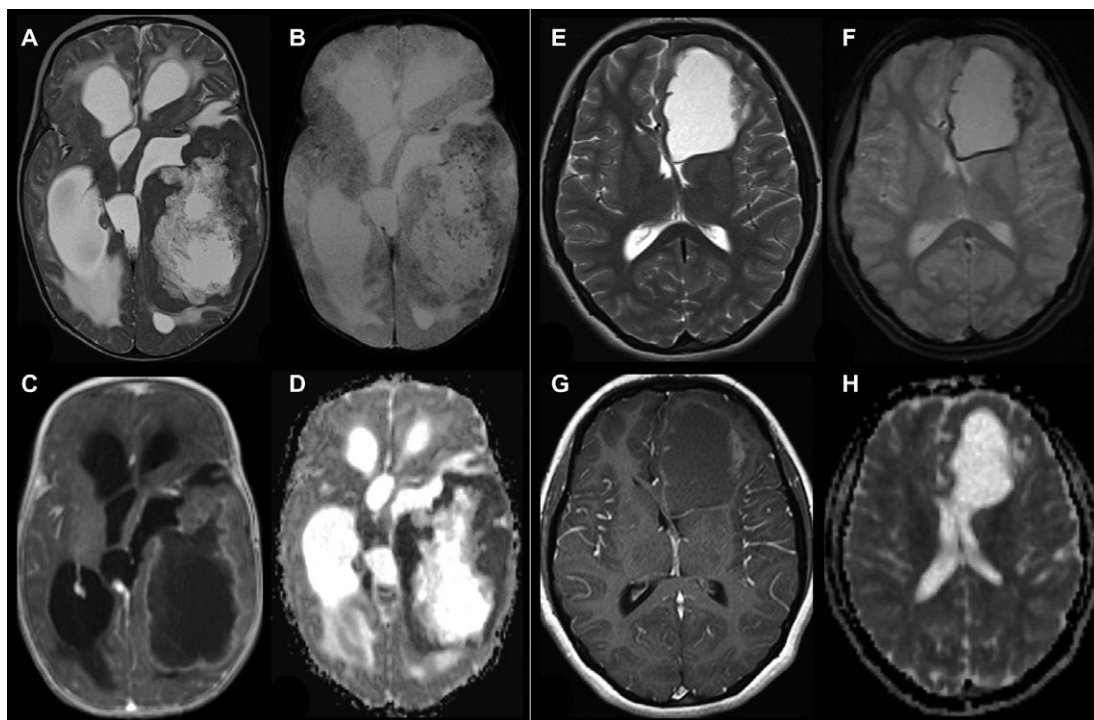

Figure 1. Radiological findings in two patients with *YAP1-MAMLD1*-fused ependymoma. (A–D; Patient #9) 4 months old infant with a huge left temporal tumor, a large cystic part surrounded by solid tumor, which is isointense to gray matter on T2-weighted image (A) and punctuated hemorrhages in the solid part a small rim along the cyst wall (T2*, B). The solid part of the tumor shows a garland-shaped enhancement (C) and ADC values are decreased compared to gray matter. T2 and ADC changes are compatible with a higher cell density

of the tumor. (E–H, patient # 6) 15-year-old girl with a left frontal tumor without edema consisting of a large cyst and a small solid part at the lateral border. The solid part is nearly isointense to gray matter in T2-weighted image (E). T2* (F) reveals subtle punctuated hemorrhages in the solid part a small rim along the cyst wall. The solid part of the tumor shows a faint enhancement on T1-weighted image (G) and the apparent diffusion coefficient (ADC) is comparable to the gray matter.

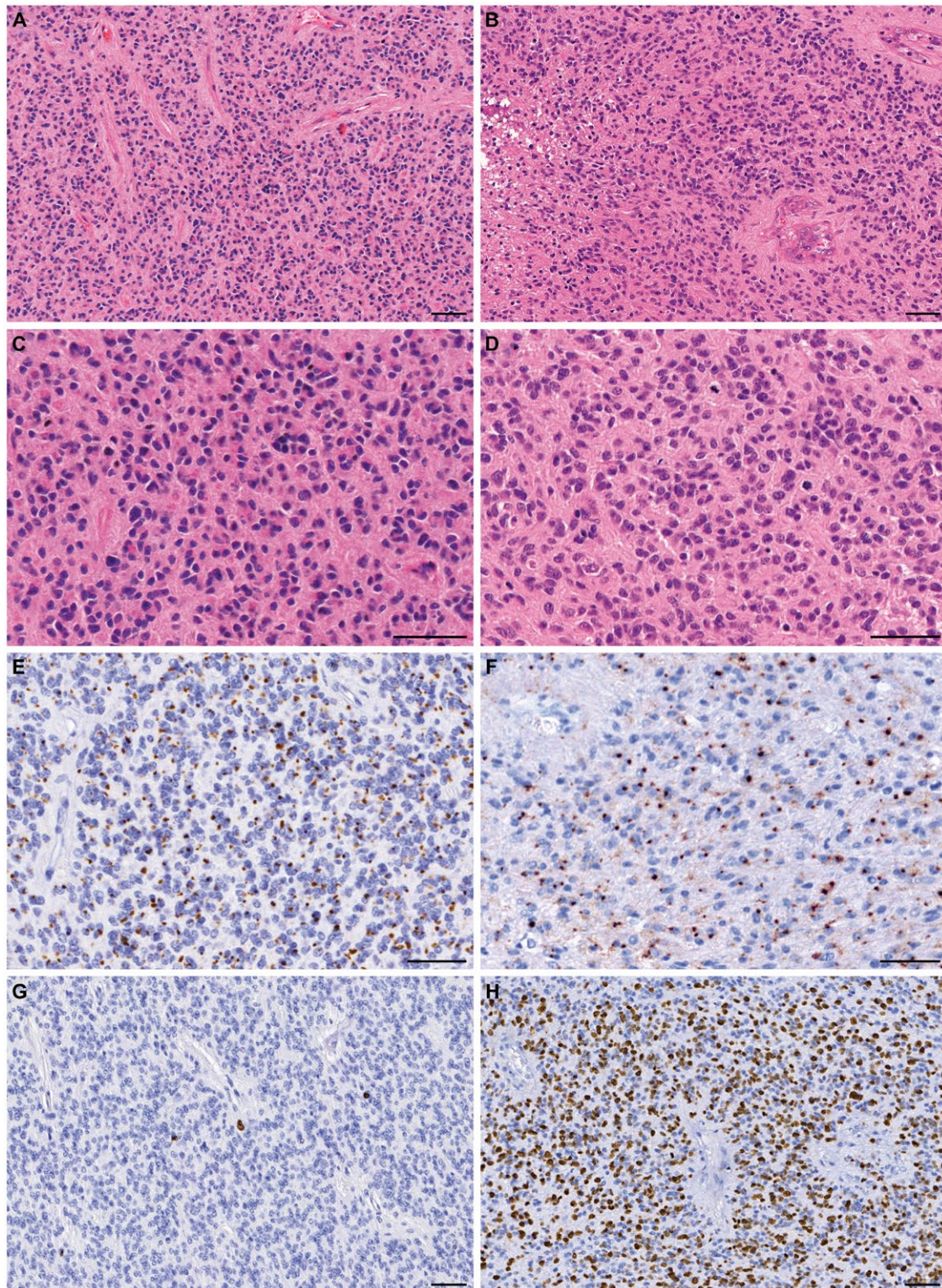

Figure 2. Representative morphology and immunophenotype of ependymomas with *YAP1-MAMLD1* fusion. Panels on the left (**A, C, E, G**) are from patient #1, and panels on the right (**B, D, F, H**) from patient #10. All tumors in this series showed densely populated areas and perivascular pseudorosettes, as can be observed in H&E stained slides from the two tumors (**A**) and (**B**). In (**B**) vascular proliferation and necrosis can be observed. At higher magnification (**C–D**) the

characteristic tumor cells with small nuclei, and eosinophilic cytoplasm are seen, as well as a brisk mitotic activity in (**D**). Panels (**E**) and (**F**) show the strong and diffuse dot-like epithelial membrane antigen (EMA) expression. Panels (**G**) and (**H**) highlight the strikingly variable proliferation index (Ki67 expression), very low in the areas shown from tumor on the left (**G**) and high in the tumor on the right (**H**). bar, 50 μ m.

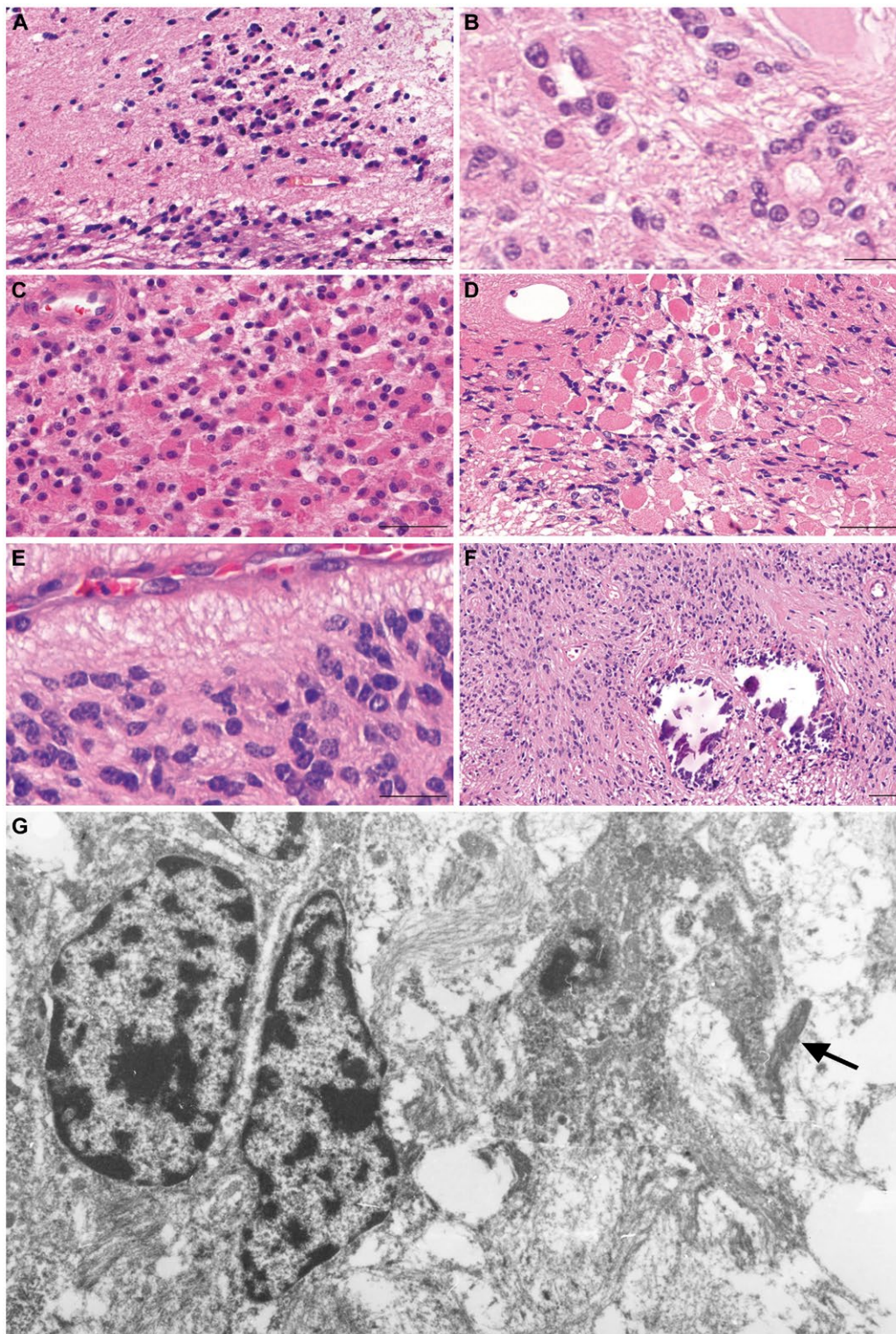

Figure 3. Morphological and ultrastructural features of *YAP1-MAMLD1*-fused ependymomas. Although generally well demarcated from surrounding brain parenchyma, 7/15 tumors showed focally invasive tumor cells or tumor cell clusters as depicted in panel (A). True ependymal rosettes were also often present (B). Another common feature were tumor cells with eosinophilic, granular cytoplasm, sometimes with well-defined boundaries, peripherally placed nuclei and tendency to form small groupings. (C). Eosinophilic granular bodies were also

found, in the case shown in (D) these structures were very abundant. In (E), one observes the small nuclei with homogenous chromatin, yet pleomorphic often angulated contours. Calcifications were also frequent, as shown in (F). Similar nuclear features to those depicted in (E) are observed by electron microscopy performed in a sample from patient #4 (G). In addition, abortive cilia (arrow) can be observed as an indicator of ependymal differentiation. Bars in (A), (C), (D), (F) 50 μ m, in (B), (E), 20 μ m.

nuclei with polygonal angulated contours, in five of which as a predominant feature and in seven cases focally (Figures 2c,d and 3e). In two cases, a focal marked nuclear pleomorphism was identified, without increased mitotic activity in these areas. The nuclear chromatin texture appeared relatively dense and homogeneous. Tumor cell cytoplasm were eosinophilic with mostly indistinct borders. Nevertheless, in eight cases tumor cells with well-demarcated, granular eosinophilic cytoplasm, some reminiscent of mini-gemistocytes, often grouped in small clusters were seen (Figure 3c). Interestingly, eight tumors displayed eosinophilic granular bodies, either very focally (2), focally (4) or conspicuously (2) (Figure 3d). While the granular bodies showed variable PAS positivity, only focal cytoplasmic granular positivity was observed in most cases. There was no evidence of neuronal, in particular neurocytic or gangliocytic differentiation.

According to the revised 2016 WHO classification of tumors of the CNS, a WHO grade II was assigned to 4 tumors and a WHO grade III to 11. Mitotic activity ranged from 0 to 1 mitotic figure/10 high power fields (HPF) in WHO grade II tumors and from 10 to 61 mitoses/10 HPF in WHO grade III tumors. The proliferation index assessed by Ki67 staining of nuclei was less than 5% in all WHO grade II tumors and was higher than 10% in the most proliferative areas of WHO grade III tumors. The Ki67 labeling index typically varied in different areas within individual tumors. Four tumors exhibited discrete nodules with both high cell density and high proliferative index as compared to other tumor regions. In accordance with the variable mitotic index (see also Supplementary Table S2) the proliferation index was quite variable (Figure 2g,h).

True ependymal rosettes were detectable in seven cases, always focally (Figure 3b). Papillary areas, clear cell morphology or tancytic differentiation was absent. Necrosis was present in 13 cases, including two WHO grade II tumors, and was often extensive. Calcifications were present in 9/15 tumors (Figure 3f). Microvascular endothelial proliferation was seen in 13 cases. Tumors were generally well demarcated from surrounding brain parenchyma which often showed prominent reactive gliosis. However, microscopic foci of peritumoral invasion of surrounding brain parenchyma were frequently observed (7/15 cases) (Figure 3a).

Most tumors displayed perivascular expression of GFAP and variable positivity for neural MAP2. Positivity for the transcription factor Olig2 was seen in two cases only and was restricted to rare isolated tumor cells in these. Interestingly, all tumors depicted striking widespread and strong positivity for EMA, all with a dot-like sometimes also ring-like intracytoplasmic pattern (Figure 2e,f). EMA expression was restricted to such structures in most cases; only in two cases, a diffuse granular cytoplasmic or cell membrane-oriented pattern was observed in addition. Cell nuclei were negative for p65 RelA protein. No positivity for LICAM was observed in any of the 11 cases which could be tested for this antigen. Cytoplasmic neurofilaments were only found in single tumor cells in two cases. The essentially solid nature of the tumors in this series

was also documented by the absence of preexisting neurofilament-positive axons in the tumor tissue. Only two tumors showed focally entrapped axons, exclusively located in their periphery.

As increased expression of Claudin-1 has been reported in YAP fusion-positive ependymomas (18) we analyzed immunohistochemical expression of Claudin-1. In 9 of 13 cases Claudin-1 was found widely expressed. Two further cases showed only focal expression; two were negative. We used five posterior fossa group A ependymomas and five *RELA* fusion-positive ependymomas as control; most cases were positive for Claudin-1 (data not shown).

Electron microscopy

Ependymal differentiation could be confirmed by the presence of abortive cilia. The angulated nuclei contours observed on H&E slides were also well depicted by electron microscopy (Figure 3g).

Detection of YAP1-MAMLD1 fusion mRNA

In all cases, *YAP1-MAMLD1* fusions were confirmed by RT-PCR and sequencing. In 14/15 tumors a fusion between *YAP1*-exon 5 and *MAMLD1*-exon 3 as detected. In a single case (case #6), a fusion between *YAP1*-exon 5 and exon 2 of *MAMLD1* (transcript variant 2) was detected (Figure 4a).

FISH analysis

By FISH analysis, 4 of 9 cases tested showed a rearrangement of *YAP1*. In one case, a classical rearrangement with one fused and one break-apart signal was found in each nucleus. In three cases, unbalanced rearrangements with one fused and one 5'*YAP1* signal was identified, while the signal for the 3' probe of *YAP1* was lost indicating a deletion of the 3' end of *YAP1*. Examples of both patterns of alterations are shown in Figure 4b,c. Five cases were not informative because of failed FISH analysis, most likely due to insufficient quality of the archival FFPE material. FISH results are summarized in supplementary Table S3.

Genome-wide copy number analysis by molecular inversion probe assay

MIP yielded interpretable results for 14/15 patients tested. In one case, the assay failed due to extensive fragmentation of the DNA extracted. A summary plot is depicted in Figure 4d and most frequent recurrent alterations are summarized in Supplementary Table S3. Most tumors showed stable genomic profiles. Two tumors (from patients #5 and #6) appeared polyploid. Copy number alterations of the *YAP* locus (11q22) were present in 8/14 patients, of which 7 displaying losses, with indication of a break in *YAP1* in 6 patients. One patient had loss of the *YAP1* locus without evidence for a break within the *YAP1* gene

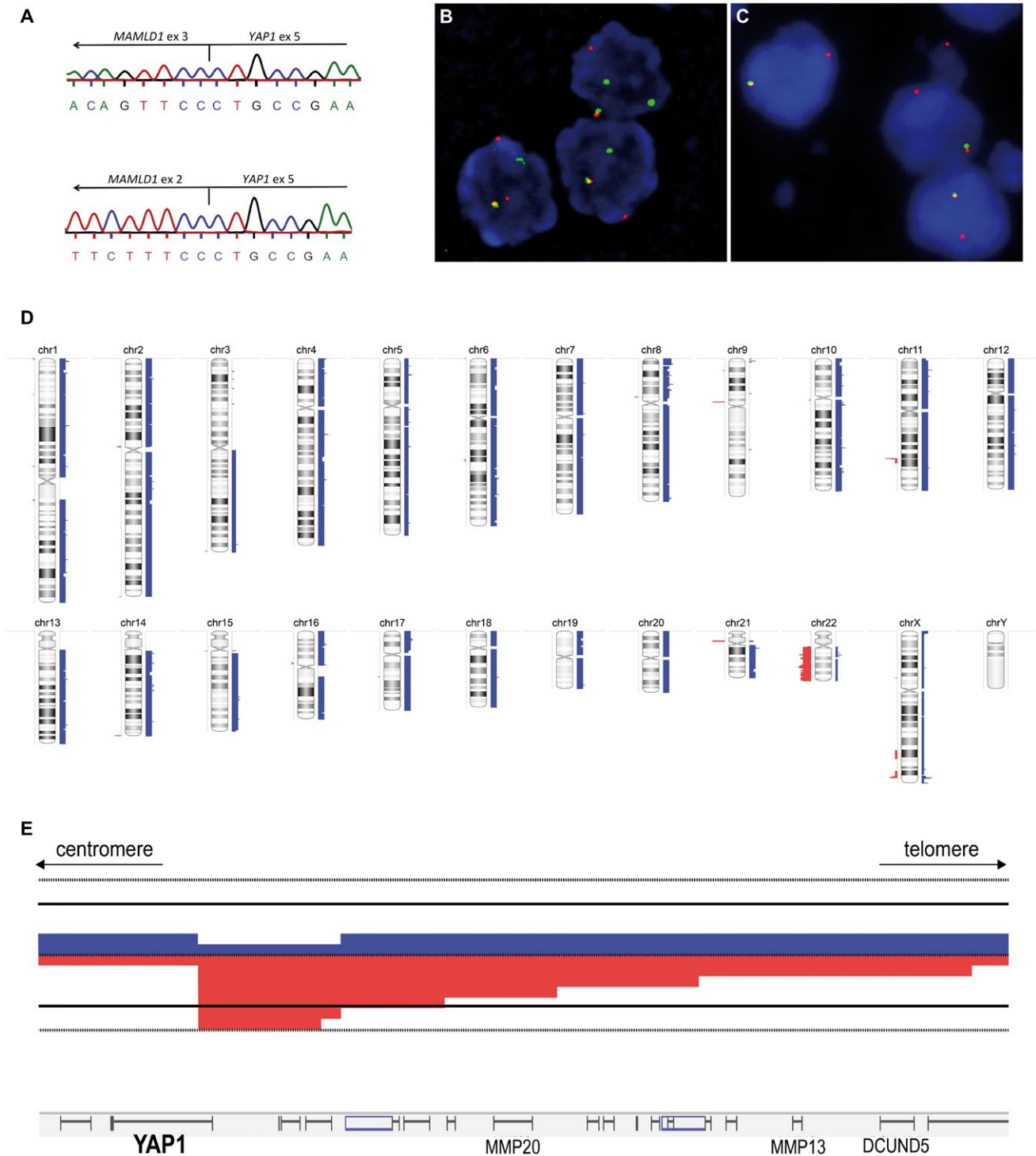

Figure 4. Molecular and cytogenetic features of ependymomas with *YAP1-MAMLD1* fusions. **(A)** shows cDNA sequencing of two distinct fusions. On the top the most common type is shown, between *YAP1*-exon 5 and *MAMLD1*-exon3 seen in 14 cases and on the bottom the fusion *YAP1*-exon 5 and *MAMLD1*-exon 2 detected in a single case (#6). In **(B)** and **(C)**, two different patterns observed by *YAP1* FISH, confirming the *YAP1*-rearrangement. In **(B)** a classic rearrangement with one fused (normal) and one break-apart signal in each nucleus (*3'YAP1*: green signal; *5'YAP1*: red signal) is shown (patient #4). In **(C)** images of a rearrangement with one fused signal and a single *5'YAP1* (unbalanced

rearrangement with loss of the 3'locus during the translocation; *3'YAP1*: green signal; *5'YAP1*: red signal) (patient #14). In **(D)** a virtual karyotype (summary plot) of 14 ependymoma with *YAP1-MAMLD1* fusion analyzed by MIP assay is shown. Gains are indicated by blue bars on the right side of each chromosome, losses are shown in red on the left side. Thickness of the bars indicates the frequency of alterations. chr, chromosome. In **(E)**, a detailed view on the *YAP1* locus is shown at higher magnification revealing focal copy number alterations. Six cases had a breakpoint within the *YAP1* gene with copy number loss of 3' regions of *YAP1*.

and one patient had a gain of the whole chromosome 11, including the *YAP1* locus. A summary plot showing the *YAP1* locus alterations is shown in Figure 4e. Focal copy number alterations in the *MAMLD1* locus (Xp28) were seen in 10 cases, of which 5 showed gains and 5 showed losses in this region. Eight of 14 cases showed an indication for a break in *MAMLD1*. In addition, 4/14 cases exhibited monosomy 22. One further case had regional losses of chromosome 22. The common region of loss encompasses 22q12.3–22q13.3.

Clinical characteristics

Clinical data are summarized in Table 1. From 15 studied patients, 13 were female and 2 were male. Twelve patients were younger than 3 years at diagnosis. Median age was 8.2 months. Information regarding treatment and clinical follow-up was available for all patients (mean duration of follow-up was 6.4 years, median 4.8 years, range 0.6–16 years). One patient died very early due to surgical complications and was therefore not included in the outcome analysis. All patients were initially treated by surgical excision of the tumor. Complete resection was achieved for 11/14 patients after one ($n = 6$), two ($n = 4$) or three ($n = 1$) surgical procedures. Three patients had residual disease after surgery: patient #1 who has stable residue with a follow-up of 15 years, patient #4 without detectable residue after chemo-/radiotherapy and patient #15 with a follow-up of 15 months. Two patients had progressive

disease. Patient #10 underwent a total resection followed by adjuvant chemotherapy and showed a relapse 6 months later, which was treated by surgery and proton therapy. Two years later there was no evidence of disease. Patient #14 had residual disease after first surgery, which progressed 4 months later during chemotherapy. The tumor was completely resected in a second surgical procedure and postsurgical follow-up in two months was uneventful. Four patients were treated by a combination of chemotherapy and radiotherapy, five by postoperative chemotherapy only and two by radiotherapy only, according to the age- and risk-adapted protocols. Notably, three patients did not receive any postoperative treatment, of which two had WHO grade II tumors and one an anaplastic WHO grade III tumor. Apart from the patient who died during surgery, all patients were alive, without evidence of progressive disease at latest follow-up (Figure 5).

DISCUSSION

It has been postulated for a long time that supratentorial ependymomas of childhood may have a different biology from ependymomas in other locations, but the underlying biology was unclear until the recurrent *C11orf95-RELA* fusion was identified in the majority of supratentorial ependymomas. The entity “RELA fusion-positive ependymoma” was included in the revised WHO classification in 2016. A second recurrent fusion was found involving the genes encoding the transcriptional cofactors *Yap1* and

Table 1. Clinical data of the patient cohort.

Patient	Sex	Age at dx (y)	WHO grade	Number of surgeries performed	Residual disease	Chemotherapy	Relapse	Radiotherapy	Death	OS (Y)	EFS (Y)
1	f	0.26	III	1	Yes	E-HIT2000	No (constant residual)	Yes (total 56 Gy)	No	15.00	15.00
2	f	0.56	III	2	No	E-HIT2000	No	No	No	11.28	11.28
3	f	1.80	III	1	No	E-HIT 2000	No	Yes (total 54Gy)	No	9.03	9.03
4	m	0.97	III	1	Yes	E-HIT2000	No	Yes (proton, total 54 Gy)	No	5.57	5.57
5	f	6.62	II	1	No	No	No	Yes (total 68Gy)	No	1.36	1.36
6	f	14.59	II	1	No	No	No	Yes (total 68 Gy)	No	3.66	3.66
7	m	0.11	III	1	died during surgery	No	-	No	Yes	0	0
8	f	0.68	III	2	No	E-HIT2000	No	No	No	4.11	4.11
9	f	0.34	III	1	No	E-HIT2000 (3 cycles), 6 cycles temozolamide	No	No	No	3.40	3.40
10	f	0.33	III	1	No	I-HIT-MED	Yes	Yes (proton, total 54 Gy)	No	2.18	0.49
11	f	1.53	II	2	No	No	No	No	No	16.01	16.01
12	f	0.04	III	3	No	No	No	No	No	7.12	7.12
13	f	6.01	II	1	No	No	No	No	No	9.53	9.53
14	f	1.18	III	2	No	I-HIT-MED	Yes (progression after first surgery)	No	No	0.61	0.35
15	f	0.28	III	1	Yes	E-II/5 cycles PEI	No	No	No	1.28	1.28

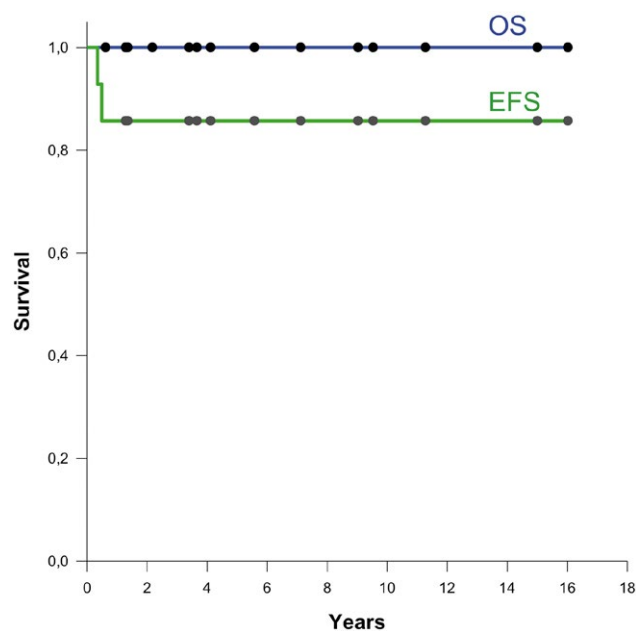

Figure 5. Overall survival (OS) and event-free survival (EFS) ($n = 14$).

Mamld1. Its biological significance was not clear since *YAP1* is known to be involved in various genetic abnormalities such as amplifications in some tumors and fusions with different partner genes. In addition, several other fusions have been identified in ependymomas (17), some of which were not recurrent and some occurred on the RNA level without underlying DNA mutations. The recurrent *YAP1-MAMLD1* fusion has been demonstrated to occur on the genomic level (20), also confirmed in this study by FISH.

We studied the histopathology of ependymomas with *YAP1-MAMLD1* fusion, and observed characteristic features in every single case: areas of high cellularity, perivascular pseudorosettes, relatively monomorphic small tumor cells, often angulated or at least focally irregularly shaped nuclei with mottled and dense chromatin. Despite the presence of focal clusters of infiltrating cells in some cases, a diffuse infiltrative growth pattern was absent at the tumor margins. This is in line with the sharp demarcation seen in other ependymoma variants. Interestingly, several cases displayed eosinophilic granular bodies, which are not typical for ependymal tumors. A characteristic feature of *YAP1-MAMLD1* fusion-positive tumors was a strikingly strong and widespread dot-like and sometimes ring-like intracytoplasmic EMA expression. At lower density, such structures frequently occur in other ependymoma variants and are believed to represent microlumina. As expected, none of the *YAP1-MAMLD1* fusion-positive ependymomas showed a nuclear p65 RelA accumulation typical for NF κ B-activated, RELA fusion-positive supratentorial ependymoma (6,21).

As Claudin-1 overexpression has been shown in ependymomas with *YAP1-MAMLD1* fusion (18), we investigated

whether immunohistochemical detection of Claudin-1 could be of diagnostic value in its differential diagnoses. Although Claudin-1 was positive in most tumors with *YAP1-MAMLD1* fusions, positivity was also seen in other ependymoma variants, and thus proved to be nonspecific.

Cytogenetically, our data are also in accordance with the previous reports on few *YAP1-MAMLD1*-fused ependymomas showing rare chromosomal imbalances and frequent local aberrations occurring around the *YAP1* locus in 9/13 patients in the series by Pajtler *et al* (18). In the present series, focal *YAP1* aberrations were found in 7/14 patients. Focal loss in the telomeric regions on chromosome 11 (*YAP1* locus) with a break within *YAP1* were detected in six cases. The FISH results were in total concordance with the MIP results. The cases showing a typical FISH break-apart signal and in addition, a loss of one telomeric (green) signal showed also loss of this region in MIP. Furthermore, we identified frequent alterations of the *MAMLD1* locus on Xq28 in the majority of patients as a prominent genetic feature. While most cases showed a stable genome with few chromosomal alterations (with chromosome 22 loss as the most frequent whole chromosomal copy number aberration), two cases showed polyploidy; both were WHO grade II tumors that occurred in older children (6 and 14.6 years at diagnosis). Extensive microchromothripsis proposed as a hallmark of RELA fusion-positive ependymomas was not identified in this cohort. Therefore, chromosomal alterations are clearly different between RELA fusion-positive and *YAP1-MAMLD1* fusion-positive ependymomas.

Our results confirm some of the epidemiological findings described in retrospective cohorts, showing a predominance of ependymomas with *YAP1-MAMLD1* fusion among young female children. In the present series, 13/15 patients were female and only 3/15 were older than 3 years at diagnosis.

In contrast to supratentorial ependymomas with RELA fusion which were described to be preferentially located in the cerebral cortex carrying predominant cystic components (4,15), *YAP1-MAMLD1*-fused ependymomas showed intra-/periventricular location and prominent multinodular components, irrespective of cystic changes. The T2-signal isointense to the cortex matched well with the high cellularity of *YAP1-MAMLD1*-fused ependymomas.

Although the few *YAP1-MAMLD1* cases described so far seem to have a more favorable prognosis compared to RELA fusion-positive ependymomas, a detailed outcome analysis of these patients was not available. As patients in our series were analyzed retrospectively, and treated with different protocols it is hard to draw definitive conclusions on the behavior of the tumors. Yet, a very striking finding in our cohort was an excellent outcome with 100% of children alive at a median follow-up of 4.8 years, although one patient (#14) had to be reoperated and one patient (#10) was irradiated after tumor progression. One patient (#1) with a WHO grade III tumor has residual stable disease after irradiation and chemotherapy under German E-HIT2000 protocol. Most interestingly, three patients did not receive any postoperative oncological

treatment, two patients (#11, #13) with WHO grade II tumors and one (#12) with a WHO grade III tumor. The favorable clinical outcome in this case is surprising, as this tumor was histopathologically highly malignant showing abundant necrosis, vascular proliferation and mitotic activity (more than 100 mitoses in 10 high power fields, labeled with phospho-histone 3 as a mitotic marker). In fact, two of three patients with tumors corresponding to WHO grade II were older than 6 years, but the third patient (#11) was 18 months old at diagnosis. Although the number of patients analyzed is too small to allow conclusions, it is tempting to speculate if there could be a possible relation between patient age and proliferation activity in these tumors.

Further studies are urgently needed to determine if a specific treatment protocol should be offered to children with *YAP1-MAMLD1*-fused ependymomas. Current standard treatment for ependymomas is surgery followed by high-dose radiotherapy for children over 12 months without evidence of disseminated disease. Patients with *YAP-MAMLD1* fusion-positive ependymomas may qualify for a reduction of treatment intensity in clinical trials with the aim to avoid the deleterious late effects of radiotherapy. As these tumors are rare, prospective clinical studies with a significant number of patients will be difficult to achieve and collaborative work will be important for further assessment of clinical behavior and optimal treatment.

Regarding the diagnosis we recommend to test supratentorial *RELA* fusion-negative ependymomas of childhood for this recurrent fusion. As the fusion transcript is highly expressed, RT-PCR and subsequent sequencing represents a simple and robust technology applicable on standard diagnostic FFPE material. Direct identification of the fusion transcripts by specific probes by Nanostring technology may represent an alternative assay. In addition, FISH analysis with break-apart probes for *YAP1* and *MAMLD1* may be employed or methylation profiling because such tumors show a characteristic epigenetic signature. However, the last two assays provide only indirect evidence for this entity. In diagnostic neuropathology, direct tests for specific genetic events should be preferred. Since specific and sensitive immunohistological surrogate markers (comparable with p65-RelA nuclear staining for *RELA* fusion-positive ependymomas) are still lacking, a prescreening assay for these cases is currently not available; we therefore recommend to test all *RELA* fusion-negative supratentorial ependymomas for *YAP1-MAMLD1* fusions.

Our data show that ependymomas carrying *YAP1-MAMLD1* fusions represent a distinct disease entity showing characteristic epidemiological, neuroradiological, histopathological, genetic and clinical features.

ACKNOWLEDGMENTS

This study was supported by funding on the German Childrens Cancer Foundation (grant DKS 2014_17).

REFERENCES

- Antonescu CR, Le Loarer F, Mosquera JM, Sboner A, Zhang L, Chen CL *et al* (2013) Novel YAP1-TFE3 fusion defines a distinct subset of epithelioid hemangioendothelioma. *Genes Chrom Cancer* **52**:775–784.
- Bao Y, Hata Y, Ikeda M, Withanage K (2011) Mammalian Hippo pathway: from development to cancer and beyond. *J Biochem (Tokyo)* **149**:361–379.
- Beroukhi R, Getz G, Nghiemphu L, Barretina J, Hsueh T, Linhart D *et al* (2007) Assessing the significance of chromosomal aberrations in cancer: methodology and application to glioma. *Proc Natl Acad Sci U S A* **104**:20007–20012.
- Figarella-Branger D, Lechapt-Zalcman E, Tabouret E, Jünger S, de Paula AM, Bouvier C *et al* (2016) Supratentorial clear cell ependymomas with branching capillaries demonstrate characteristic clinicopathological features and pathological activation of nuclear factor-kappaB signaling. *Neuro-Oncol* **18**:919–927.
- Fukami M, Wada Y, Okada M, Kato F, Katsumata N, Baba T *et al* (2008) Mastermind-like domain-containing 1 (*MAMLD1* or *CXorf6*) transactivates the *Hes3* promoter, augments testosterone production, and contains the *SF1* target sequence. *J Biol Chem* **283**:5525–5532.
- Gessi M, Giagnacovo M, Modena P, Elefante G, Gianni F, Buttarelli FR *et al* (2017) Role of immunohistochemistry in the identification of supratentorial *C11ORF95-RELA* fused ependymoma in routine neuropathology. *Am J Surg Pathol* 2017 Dec 20. [Epub ahead of print]. doi:10.1097/PAS.0000000000000979.
- Konsavage WM, Kyler SL, Rennoll SA, Jin G, Yochum GS (2012) Wnt/ β -catenin signaling regulates Yes-associated protein (YAP) gene expression in colorectal carcinoma cells. *J Biol Chem* **287**:11730–11739.
- Lamar JM, Stern P, Liu H, Schindler JW, Jiang Z-G, Hynes RO (2012) The Hippo pathway target, YAP, promotes metastasis through its TEAD-interaction domain. *Proc Natl Acad Sci U S A* **109**:E2441–E2450.
- Lin L, Sabnis AJ, Chan E, Olivas V, Cade L, Pazarentzos E *et al* (2015) The Hippo effector YAP promotes resistance to RAF- and MEK-targeted cancer therapies. *Nat Genet* **47**:250–256.
- Lorenzetto E, Brenca M, Boeri M, Verri C, Piccinin E, Gasparini P *et al* (2014) YAP1 acts as oncogenic target of 11q22 amplification in multiple cancer subtypes. *Oncotarget* **5**:2608–2621.
- Louis D, Ohgaki H, Wiestler OD, Cavenee WK (eds) (2016) *WHO Classification of Tumours of the Central Nervous System*, 4th edn. IARC Press: Lyon.
- Mack SC, Pajtler KW, Chavez L, Okonechnikov K, Bertrand KC, Wang X, *et al* (2018) Therapeutic targeting of ependymoma as informed by oncogenic enhancer profiling. *Nature* **553**:101–105.
- Malgulwar PB, Nambirajan A, Pathak P, Faruq M, Rajeshwari M, Singh M, *et al* (2018) *C11orf95-RELA* fusions and upregulated NF-KB signalling characterise a subset of aggressive supratentorial ependymomas that express *L1CAM* and *nestin*. *J Neurooncol* **138**:29–39.
- McElhinny AS, Li J-L, Wu L (2008) Mastermind-like transcriptional co-activators: emerging roles in regulating cross talk among multiple signaling pathways. *Oncogene* **27**:5138–5147.
- Nowak J, Jünger ST, Huflage H, Seidel C, Hohm A, Vandergrift LA *et al* (2018) MR imaging phenotype of *RELA*-fused

- pediatric supratentorial ependymomas. *Clin Neuroradiol* [Epub ahead of print]. doi:10.1007/s00062-018-0704-2.
16. Ogata T, Sano S, Nagata E, Kato F, Fukami M (2012) MAMLD1 and 46, XY disorders of sex development. *Semin Reprod Med* **30**:410–416.
 17. Olsen TK, Panagopoulos I, Gorunova L, Micci F, Andersen K, Kilen Andersen H *et al* (2016) Novel fusion genes and chimeric transcripts in ependymal tumors. *Genes Chromosomes Cancer* **55**:944–953.
 18. Pajtler KW, Witt H, Sill M, Jones DTW, Hovestadt V, Kratochwil F, *et al* (2015) Molecular classification of ependymal tumors across all CNS compartments, histopathological grades, and age groups. *Cancer Cell* **27**:728–743.
 19. Park HW, Kim YC, Yu B, Moroishi T, Mo J-S, Plouffe SW *et al* (2015) Alternative Wnt signaling activates YAP/TAZ. *Cell* **162**:780–794.
 20. Parker M, Mohankumar KM, PUNCHIHEWA C, Weinlich R, Dalton JD, Li Y *et al* (2014) C11orf95-RELA fusions drive oncogenic NF- κ B signalling in ependymoma. *Nature* **506**:451–455.
 21. Pietsch T, Wohlers I, Goschzik T, Dreschmann V, Denkhäus D, Dörner E *et al* (2014) Supratentorial ependymomas of childhood carry C11orf95-RELA fusions leading to pathological activation of the NF- κ B signaling pathway. *Acta Neuropathol (Berl)* **127**:609–611.
 22. Wang Y, Cottman M, Schiffman JD (2012) Molecular inversion probes: a novel microarray technology and its application in cancer research. *Cancer Genet* **205**:341–355.
 23. Wang Y, Pan P, Wang Z, Zhang Y, Xie P, Geng D *et al* (2017) β -catenin-mediated YAP signaling promotes human glioma growth. *J Exp Clin Cancer Res CR* **36**:136–146.
 24. Yun Y, Bergmann M, Klein H, Sternowsky HJ (1995) Congenital myopathy with focal loss of cross striations: a case report with morphologic and immunohistochemical study. *Gen Diagn Pathol* **141**:155–160.

SUPPORTING INFORMATION

Additional supporting information may be found in the online version of this article at the publisher's web site:

Table S1. Preoperative neuroradiological features.

Table S2. Morphology and immunophenotype.

Table S3. FISH and MIP results.